Role of Multidetector CT in Blunt Abdominal Trauma

Praveen Kumar John¹, Arif KhanS², Ganesh K³, Francis N. P. Monteiro⁴

¹Associate Professor, Department of Radio-Diagnosis, A.J. Institute of Medical Sciences and Research Centre, NH 17, Kuntikana, Mangalore -575004. ²Assistant Professor, Department of Radio-Diagnosis, Sreemookambika Medical College, Thiruvananthapuram, ³Professor, Department of Radio-Diagnosis, A.J. Institute of Medical Sciences and Research Centre, NH 17, Kuntikana, Mangalore -575004, ⁴Professor, Department of Forensic Medicine & Toxicology, A.J. Institute of Medical Sciences and Research Centre, NH 17, Kuntikana, Mangalore -575004, ⁴Professor, Department of Forensic Medicine & Toxicology, A.J. Institute of Medical Sciences and Research Centre, NH 17, Kuntikana, Mangalore -575004.

Abstract

Background: Computed Tomographic (CT) evaluation of Abdomen has become the mainstay of management of all types of trauma to abdomen, in particularly blunt trauma abdomen. This change is mainly attributable to the ability of CT scanning to produce most detailed images of the areas of study or interest. CT can determine the source of hemorrhage. However CT is not that accurate in detecting all types of injuries for example, mesenteric injuries and small bowel injuries are sometimes detected surgically only and missed in CT imaging. Aims and Objectives: 1. To study with the aid of multi detector CT (MDCT), different traumatic pathologies of abdomen in blunt trauma. 2. To corelate imaging findings with surgical findings or clinical data. 3. To evaluate the accuracy of CT in detecting various lesions by statistical analysis. Subjects and Methods: The study was conducted in the Department of Radiodiagnosis at A.J Institute of Medical Sciences and Research Center, Mangalore. Patients with history of Road Traffic Accidents, Fall, or assault or other causes where clinically blunt trauma of abdomen is suspected and referred for CT abdomen were studied using Multidetector CT (MDCT) A total of 56 patients with abdominal trauma who underwent Computed Tomography (CT) examination were included. CT findings were compared with surgical findings in 37 operated cases. Results: A total number of 56 cases were selected based on Ultrasound and Clinical inferences for CT evaluation. 37 cases underwent surgery and remaining were managed conservatively. On correlating with surgical findings MDCT has a sensitivity of 80%, specificity of 95% for detecting solid organ injury and the PPV and NPV were 97% and 70% respectively. Meanwhile for detection of Hollow Viscus Injury (HVI) sensitivity and specificity were75% and 96% respectively. Conclusion: MDCT is the gold standard for evaluation of blunt trauma abdomen. Prompt imaging in proper technique and expertise in reporting improves the detection rate and accuracy of all types of abdominal injuries associated with blunt trauma abdomen. While MDCT diagnosis of solid organ injury is highly accurate, the detection rate of hollow viscus injury and bladder injury is not optimal. Bladder injuries particularly extra-peritoneal type should be further analyzed by ascending urethrogram to confirm it as well as to rule out urethral injury.

Keywords: Computed tomography, Blunt trauma, Abdomen, Injuries.

Corresponding Author: Dr Arif Khan S, Alif Villa,614/15, Edamanakuzhi, Thekkekulam road, Balaramapuram, Trivandum 695501.

Received: April 2018 Accepted: June 2018

Introduction

The economic impact, morbidity and mortality resulting from trauma in general, and blunt abdominal trauma in particular, are substantial. Blunt abdominal trauma makes up 75% of all blunt trauma and is the most common example of this injury.^[11] Unlike penetrating abdominal trauma, where management is largely determined clinically, the diagnosis of blunt abdominal injury by clinical examination is unreliable, particularly in patients with a decreased level of consciousness.^[22] Confirmation of the presence or absence of injury therefore relies largely on the use of diagnostic adjuncts.

In a large prospective observational study of patients with blunt poly-trauma but no clinical signs of injury found that radiological evidence of abdominal injury was present in almost 10% of patients.^[5] Recent consensus guidelines suggest that even in a low threshold of clinical suspicion of blunt trauma abdomen CT evaluation should be ordered without hesitation once we weigh the risks versus benefits of the study.^[4-5]

Accurate imaging facilitates selection for non-operative management, where appropriate, and reduces nontherapeutic laparotomy rates.^[3] The main first line investigations are ultrasound, diagnostic peritoneal lavage, and computed tomography.. CT scanning often provides the most detailed images of traumatic pathology and may assist determination of operative intervention7.Unlike in Diagnostic peritoneal lavage (DPL) or focused abdominal sonography for trauma (FAST), CT can determine the source of hemorrhage.^[5] Mesenteric injuries and small bowel injuries are sometimes detected surgically only and missed by CT imaging reports.^[7] The purpose of this study is to assess the sensitivity as well as specificity of MDCT scan abdomen in detecting injuries by correlating with surgical findings of the same. Ultrasound is the investigation of choice in haemodynamicallyunstable patients. Computed tomography is the investigation of choice in haemodynamically stable patients .Solid organ

injury in haemodynamically stable patients can often be managed without surgery. $\ensuremath{^{[8]}}$

Objectives of the study:

- 1. To study with the aid of Multi-Detector CT, different traumatic pathologies of abdomen in blunt trauma.
- 2. To evaluate the accuracy of CT in detecting various traumatic pathologies by statistical analysis.
- 3. To correlate study findings with existing research literature.

Subjects and Methods

The study was conducted in the Department of Radiodiagnosis at AJ Institute of Medical Sciences and Research Center, Mangalore, Karnataka, Mangalore. Patients with history of Road Traffic Accidents, fall, or assault or other causes where clinically blunt trauma of abdomen is suspected and referred for CT abdomen.

All cases underwent FAST scan in the department prior to CTscan.

Inclusion Criteria

- 1. Clinical suspicion of abdominal trauma.
- 2. All poly- trauma cases.
- 3. Hemodynamically stable patients.

Exclusion criteria

All hemodynamically unstable patients were excluded from CT evaluation unless stabilized. Due to large volume of blunt trauma suspected cases in our hospital, Cases with positive FAST ultrasound scan result or with CT findings were selected. Randomization was not required. So a total of 56 patients with abdominal trauma who underwent Computed Tomography (CT) examination were included. All cases underwent FAST ultrasound scan prior to CT. **37** cases out of 56 underwent explorative laparotomy. These cases were evaluated for correlation between radiological and surgical Findings. The remaining cases were evaluated in comparison with clinical outcome and ultrasound correlation.The study was conducted from August 2013 to October 2014.

<u>CT</u>

Out of the 56 cases studied 40 were evaluated using 64 slice Multidetector CT (Lightspeed VCT; GE Medical Systems) and remaining 16 on 128 slice Dual Energy CT (Siemen's; Somatom, Definition). All cases underwent CT evaluation with I.V contrast injection.

The parameters used for acquisition of images in CT abdomen assessment is given below

64 slice MDCT Acquisition Parameters:^[9]

Scan mode : Helical Slice thickness: 5mm

- Pitch: 1.375mm
- Rotation time: 0.5sec
- mA 300-380mA
- kV=120kVp

All acquired images were reconstructed into 0.625mm slice thickness using GE factory recon tool inbuilt in scanner.

Additional rendering were done for 3D assessment for vascular structures and bones whenever required using ADVANTAGE Workstation tool, GE.

<u>128 slice MDCT (DECT) Acquisition Parameters:</u> Scan mode: Spiral

Slice thickness: 5mm

- Pitch: 0.6mm
- Rotation time: 0.5sec
- mA = 500 625 mA (eff.mAs 200-250)
- kV=120kVp

All acquired images were reconstructed into 0.7mm slice thickness and additional adjustments like 3D rendering MPR assessment etc. were done using SYNGO.VIA tool of Seimens.

Contrast Media:

Ultravist 370 (iopromide), a low molecular weight Ionic contrast was used for the study at a dose of 1ml/kg body weight dose.

Imaging Protocol

All patients were examined pre and post administration of I.V contrast

A topogramwasacquired prior to scan proper and planner was drawn from above diaphragm to below ischium for a total distance of 512 to 766mm average according to patient's body build. Contrast was administered through a pre-programmed Pressure injector with a flow rate of 3-3.5ml per second and always were followed by 30ml saline push.

Auto imaging technique was used to accurate image acquisition with Region of Interest (ROI) marker kept in sub-diaphragmatic abdominal aorta. Image acquisition times for various phases are as follows

The post contrast study included following phases of image acquisition. After contrast administration

Arterial - 35s

Porto-venous - 45-60s

Delayed-15 min

Acquired images were analyzed by two Radiologists.Acquired CT raw images were Retro-Reconstructed using aforementioned factory software embedded in the Machine operating system. The sensitivity, specificity, positive predictive value and negative predictive value were calculated for each organ after surgical correlation.

Results & Discussion

A total number of 56 cases were studied, of which 37 cases had undergone surgery. Remaining 19 patients were managed conservatively.

In our Study RTA was seen to be the leading cause of trauma, about 71% of total cases. Majority of cases, about 38% of the affected individuals belonged to the 21- 30 years of age group, followed by 31-40 years (23%). The male to female ratio of our study was 12.5:1, shows that significantly more males were affected than females.

Lone et al, [10] in his study reports the male to female ratio

was 4.4:1

All patients underwent FAST scan prior to the CT evaluation. On comparison with the CT finding FAST scan was found to have a sensitivity of 90% and specificity of 100% for detecting hemoperitoneum.

 Table 1: Statistics of hemoperitoneum detected in FAST when compared with CT

Hemoperitoneum In Fast Scan					
Total Positive	45				
Total Negative	11				
True Negative	6				
False Negative	5				
True Positive	45				
False Positive	0				

Nauman Al Quamari et al,^[11] found out that the sensitivity and specificity of FAST in detecting intra-abdominal free fluid was calculated to be 91.9% and 94.34% respectively.In another study by Simon Fleminget al.^[12] the sensitivity, specificity of FAST scan in detecting hemoperitoneum was 94.7% and 46.2% respectively on comparison with CT findings.

Out of 56 cases A total of 31 (55%) cases Solid organ injury were detected in FAST sean.

Table no. 2Frequency of injury of solid organ detected inFAST scan

Injury	Number Of Cases	% OF 31
Liver	17	55%
Spleen	13	42 %
Kidneys	8	25 %
Multi Organ Injury	6	19%

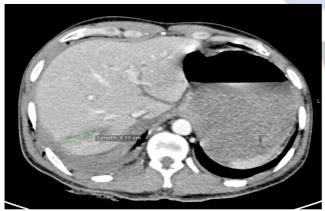

Figure 1: CECT Portal phase study, axial image showing liver laceration with sub capsular hematoma (Grade III)

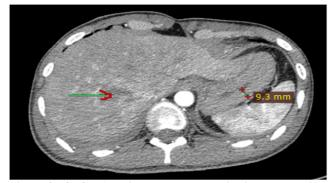

Figure 2: CECT Arterial phase study, axial images showing

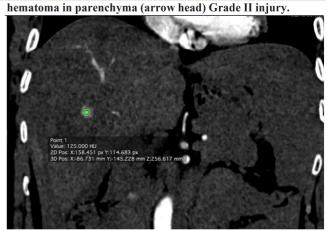

Figure 3: Coronal reformatted CT section showing active contrast extravasation in liver parenchyma (arrow head) in Arterial phase.

Active haemorrhage is identified in early arterial phase in contrast abdomen study as focal high-attenuation areas that represent a collection of extravasated contrast material secondary to arterial bleeding.^[17]

In our study39 cases showed positive CT findings of solid organ injury. Liver was the most commonly injured solid organ in 21 cases attributing to 54% of the injured cases followed by Splenic injury in 16 cases attributing to 41% of the injured and renal injuries in 11 cases attributing to 28% of the cases. Grading of injury was done according to AAST criteria. Out of the 39 cases, majority had Grade III and IV injuries (both 30%), followed by grade II injury (27%).Grade I injuries were seen in 3 cases even lesser than Grade V injuries (4).

Anderson W S et al,^[13] studied 68 patients out of which 47 patients underwentcomputed tomography for examination of abdominal injuries. Out of these 47 casesmajority of cases belonged to grade II constituting 45% of cases followed by grade IIIand grade IV with incidence of 21% & 19% respectively. Grade I and grade V wasdiagnosed in 6 and 1 case respectively out of 47 cases with incidence of 13% and 9% each.

Grade*	injury scale Type of	Description of injury
Glade		Description of injury
_	injury	
_		
1	Contusion	Microscopic or gross hematuria, urologic studies normal
	Hematoma	Subcapsular, nonexpanding without parenchymal laceration
11	Hematoma	Nonexpanding perirenal hematma confirmed to renal
		retroperitoneum
	Laceration	<1.0 cm parenchymal depth of renal cortex without urinary
		extravagation
Ш	Laceration	<1.0 cm parenchymal depth of renal cortex without collecting system rupture or urinary
		extravagation
	Laceration	Parenchymal laceration extending through renal cortex,
IV		medulla, and collecting system
	Vascular	Main renal artery or vein injury with contained hemorrhage
	• 4000101	main ronar artory of rom injury with contained hemotinage
v	Laceration	Completely shattered kidney
	Vascular	Avulsion of renal hilum which devascularizes kidney
*Advance		or bilateral injuries up to grade III
Auvanc	e one grade to	n briaterar injuries up to grade in

Asian Journal of Medical Radiological Research Volume 6 | Issue 1 | January-June 2018

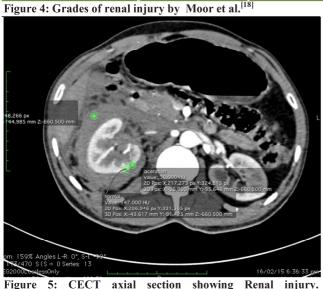

Laceration (black arrows), hematoma (white arrows)

Bowel and mesenteric injury were reported in 10 cases attributing to 25% of the total injured cases in our study. CT had a sensitivity, specificity, NPV, PPV of 75%, 96%, 0.90 and 0.88% respectively.

A 2013 study found out that for detecting bowel and mesenteric injury the sensitivity and specificity was 55.33 and 92.06 % respectively. The positive and negative predictive values were 0.61 and .89 % respectively.^[14]

We had only two cases of adrenal injury both were diagnosed by CT accurately. Both cases presented as oval shaped hematomas on evaluation.

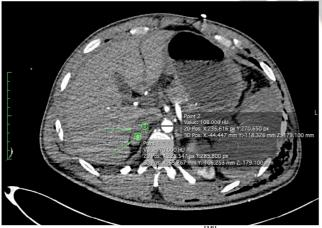

Figure 6: Adrenal hematoma (Grade V),^[18] injury

Adrenal organ injury scale					
Grade*	Description of injury				
1	Contusion				
11	Laceration involving only cortex (<2 cm)				
III	Laceration extending into medulla (≥ 2 cm)				
IV	>50% parenchymal destruction				
V	Total parenchymal destruction (including massive intraparenchymal hemorrhage)				
	Avulsion from blood supply				
*Advance	e one grade for bilateral lesions up to grade V				

Figure 7: Adrenal gland injury scale by Moor et al.^[18]

Table no: 3 Depicts the frequency of various grades of Injury in each organs as detected by MDCT

Grade Of Injury						Total	%
	I	II	Ш	IV	V	Number	OF
						Of Cases	39
Liver	3	4	4	9	1	21	54%
Spleen	0	6	6	2	2	16	41 %
Kidneys	0	3	4	3	1	11	28 %
Adrenals	0	1	0	1	0	2	5%
Pancreas	0	0	1	0	0	1	2.5%

Burks DW et al,^[15] in their study on 1120 patients followed up for blunt trauma abdomen only 2% were finally diagnosed with adrenal injuries in CT. Nineteen (83%) of theadrenal injuries appeared as discrete round to oval hematomas expanding the adrenal gland

Only one case of pancreatic fracture was reported in our study series. It was grade III on AAST criteria.

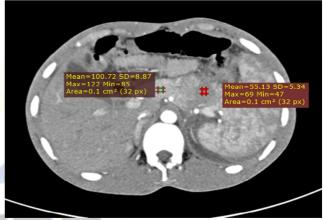

Figure 8: CT Axial scan showing intra-parenchymal hematoma of pancreas.

Akhrass R et al,^[16] in their retrospective study on pancreatic trauma analysed 16188 cases of blunt trauma and found out that pancreas was involved in 1.1 per cent of patients with penetrating injuries compared to 0.2 per cent with blunt injuries.

The sensitivity, specificity, PPV and NPV for Bladder injury on comparison with CT findings were 100%, 91.9%, 50% and 100% respectively in our study.

Summary

The detection rate sensitivity and specificity of solid organ injury by CT when compared with surgery were 97.5% and 100% respectively. Meanwhile the PPV and NPV were 100% and 94.74% respectively. For Hollow Viscus Injury, on surgical correlation the sensitivity, specificity, NPV, PPV were 75%, 96%, 90% and 88.9% respectively.

Bladder injuries were analysed separately and we found out the sensitivity, specificity, NPV, PPV of 100%, 91.9%, 50% and 100% respectively on comparison with surgical findings. All false positive cases were suspected to have extra-peritoneal type of bladder injury. On ascending urethrogram evaluation, 3 cases were found to have urethral

Asian Journal of Medical Radiological Research [Volume 6] Issue 1] January-June 2018

injury.

Of the 56 cases admitted during the period of study, 49 cases were discharged on improvement of General condition and follow up done subsequently showed no further complications on any of these patients. 6 pateints died within 48 hours post admission, 2 cases died before intervention and all remaining were post-operative cases. 1 patient was discharged on request by the patient's relatives.One case was diagnosed to have splenic rupture with massive splenomegaly, which was evaluated further for cause of splenomegaly on follow up and was found to have Chronic Myeloid Leukaemia and he is now on Chemotherapy for the same.

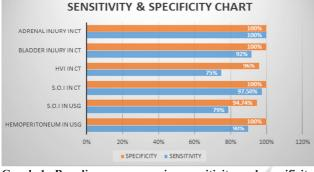

Graph 1: Bar diagram comparing sensitivity and specificity. S.O.I – SOLID ORGAN INJURY

Conclusion

MDCT is the golden standard for evaluation of blunt trauma abdomen. Prompt imaging in proper technique and expertise in reporting improves the detection rate and accuracy of all types of abdominal injuries associated with blunt trauma abdomen. While MDCT diagnosis of solid organ injury is highly accurate, the detection rate of Hollow viscus injury and bladder injury is not optimal. In examination where hemo-peritoneum in absence of solid organ injury is found high suspicion of hollow viscus injury should be made. Bladder injuries particularly extraperitoneal type should be further analyzed by ascending urethrogram in to confirm as well as to rule out urethral injury.

References

1. Root HD, Et al : Diagnostic peritoneal lavage: Surgery 1965;57:633

- Livingston DH, Lavery RF et al. Admission or observation is not necessary after a negative abdominal computed tomographic scan in patients with suspected blunt abdominal trauma: JTrauma 1998;44:273-80.
- Isenhour JL, Marx J. Advances in abdominal trauma. Emerg Med Clin North Am 2007;25:713-33
- Hoff WS, Holevar M, et al; Eastern Association for the Surgery of Trauma. Practice management guidelines for the evaluation of blunt abdominal trauma: the EAST practice management guidelines work group. J Trauma 2002;53:602-15.
- Salim A, Sangthong B, et al Whole body imaging in blunt multisystem trauma patients without obvious signs of injury: Arch Surg 2006;141:468-75.
- Jorge A. Soto, et al Multidetector CT of Blunt Abdominal Trauma. RSNA Radiology;65; 2012;673-693
- Fang JF, Wong YC, et al Usefulness of Multidetector Computed Tomography for the Initial Assessment of Blunt Abdominal Trauma Patients : World J Surg 2006 Feb;30(2):176-82 42
- Livingston DH, Lavery RF, et al. Admission or observation is not necessary after a negative abdominal computed tomographic scan in patients with suspected blunt abdominal trauma: results of a prospective, multi-institutional trial. J Trauma 1998;44:273-80.
- Adult Routine Abdomen/Pelvis CT Protocols Version 1.1 August 7, 2015 by AAPM.
- 10. https://www.aapm.org/pubs/CTProtocols/documents/AdultAbdomen PelvisCT.pdf.
- Lone GN, Peer GQ, Warn AK, Bhat AM, Warn NA. An experience with abdominal trauma in adults in Kashmir. JK Pract. 2001;8:225– 30.
- 12. Nauman Al Qamari, Raza Sayani, Muhammed Ali, Muhammad Tamim Akhtar, Focused Sonography in Detecting Hemoperitoneum in Blunt Abdominal Trauma Patients, Correlation with Computed Tomography, International Journal of Medical Imaging. Vol. 1, No. 1, 2013, pp. 7-11.
- Simon Fleming ,Ruth Bird et al Accuracy of Fast scan in blunt abdominal trauma in a major London Trauma centre; Internataional Journal of Surgery 2012;10:9,470-474
- Stephan W. Anderson, Jose C. Varghese, Brian C. Lucey, Peter A. Burke, Erwin F. Hirsch, and Jorge A. Soto Blunt Splenic Trauma: Delayed-Phase CT for Differentiation of Active Hemorrhage from Contained Vascular Injury in Patients Radiology 2007 243:1, 88-95
- Bhagvan, S., Turai, M., Holden, A., Ng, A., Civil, I. Predicting hollow viscus injury in blunt abdominal trauma with computed tomography. World J Surg. 2013;37:123–126
- Burks DW1, Mirvis SE, Shanmuganathan K. Acute adrenal injury after blunt abdominal trauma :AJR Am J Roentgenol. 1992 Mar;158(3):503-7
- Akhrass R, Yaffe MB, Brandt CP, Reigle M, Fallon WF Jr, Malangoni MA. Pancreatic trauma: a ten-year multi-institutional experience. Am Surg. 1997 Jul;63(7):598-604.
- Willmann JK, Roos JE, Platz A, et al. Multidetector CT: detection of active hemorrhage in patients with blunt abdominal trauma. AJR Am J Roentgenol 2002; 179:437-444.
- 19. Moore EE, Cogbill TH, Jurkovich MD, et al: Organ injury scaling: spleen and liver (1994 revision). J Trauma 38:323, 1995

Copyright: © the author(s), publisher. Asian Journal of Medical Radiological Research is an Official Publication of "Society for Health Care & Research Development". It is an open-access article distributed under the terms of the Creative Commons Attribution Non-Commercial License, which permits unrestricted non-commercial use, distribution, and reproduction in any medium, provided the original work is properly cited.

How to cite this article: John PK, Khan SA, Ganesh K, Monteiro FNP. Role of Multidetector CT in Blunt Abdominal Trauma. Asian J. Med. Radiol. Res. 2018;6(1):30-34.

DOI: dx.doi.org/10.21276/ajmrr.2018.6.1.8

Source of Support: Nil, Conflict of Interest: None declared.