Study of Clinical outcome of Proximal Interphalangeal Joint Fractures Treated with Suzuki Frame

Pratyay Mukherjee¹, Arijit Saha², Debajyoti Sarkar³

¹Junior Resident, Department of Orthopaedics, Burdwan Medical College, Bardhaman, West Bengal, India, ²Senior Resident, Department of Orthopaedics, Jangipur SSH, Murshidabad, West Bengal, India, ³RMO-CT, Department of Orthopaedics, Burdwan Medical College, Bardhaman, West Bengal, India.

	tra	_	
115	TKA	CT	
	ча	LL.	

Background: Proximal interphalangeal (PIP) joint injuries are very common and occur frequently after a direct axial trauma to extended finger. Different modalities of treatments are available in this type of injury such as extension block splinting, the Hynes and Giddings device, ORIF with interfragmentary screw and many others. In present study Suzuki frame has been chosen for treatment of such fractures proposed by Suzuki et al in 1994. The aims & objectives is to describe the clinical outcome of treatment of proximal interphalangeal (PIP) joint fractures by dynamic Kirschner wire fixator in the form of Suzuki Frame. **Subjects and Methods:** We reviewed our 16 consecutive cases of PIPJ fractures treated with Suzuki frame. Regular clinical and radiological evaluation was done at 2 weeks, 4 weeks, 6 week and 12 weeks follow up. Visual Analogue Score(VAS), Range of motion of the PIPJ, Average Michigan hand Score were calculated and complications if any were noted. **Result:** Average Michigan hand questionnaire was 86.31% (range from 71%-94%). The average PIP ROM 96.25° (Range 70°-120°). VAS Score improved from average pre-op 8.25 to 0.5 in post-operative period. No angular deformity or instability noted at the end of follow up. Pin tract infection reported in two patients. **Conclusion:** The Suzuki Frame is easy to apply, safe, soft tissue sparing, minimally invasive technique. It can reduce and maintain reduction of unstable proximal interphalangeal joint fractures and allow immediate post-operative PIP joint motion with minimal complications.

Keywords: Fracture, Proximal Interphalangeal Joint Fractures, Suzuki Frame

Corresponding Author: Pratyay Mukherjee, Junior Resident, Department of Orthopaedics, Burdwan Medical College, Bardhaman, West Bengal, India.

E-mail: praty1205@gmail.com

Received: 21 October 2020	Revised: 28 November 2020	Accepted: 05 December 2020	Published: 30 March 2021

Introduction

Proximal interphalangeal (PIP) joint injuries are very difficult to treat for the hand surgeons.^[1] A wide spectrum of injuries are included in fractures of the proximal interphalangeal joint ranging from stable avulsion fractures to complex fracturedislocations. Main goal of the treatment is to make the PIP joint painless, stable and mobile at the same time.^[2,3] Treatment options available for such fractures include Closed reduction and extension block pins.^[1,2] Open reduction and internal fixation of PIP joint fractures and osteochondral hemihamate autograft arthroplasty.^[3-6] Ideal treatment should include anatomical fracture alignment along with proper joint congruity as well as early initiation of range of motion. Dynamic external fixation of PIP joint fractures acts via indirect fracture reduction, maintainance of fracture alignment and allowing early joint movement ultimately results in excellent functional outcome.^[7-9] In 1990 Slade et

al. presented his dynamic distraction external fixation device fabricated from Kirschner (K) wires and rubber bands at the 59th Annual Meeting of the American Society for Plastic and Reconstructive Surgery and the design was published in 2000.^[10] Suzuki et al,^[11] and Ruland et al,^[12] published their work with a dynamic external fixator system known as the pins and rubber band traction system (PRTS).

Subjects and Methods

Study design: Institution based prospective study.

Study Area: Department of Orthopaedics, Burdwan Medical College and Hospital.

Study Population: 16 cases.

Study duration: January 2019 to March 2020.

Inclusion criteria:

- Closed fracture
- Fracture <3wks

Exclusion Criteria:

Open fracture with cut tendons or neurovascular injuries

Fracture >3wks

Parameters to be studied:

- Visual Analogue Scale Score (VAS SCORE
- Proximal Interphalangeal joint Range of Motion(PIP ROM
- Michigan Hand scores^[13]

Surgical Technique:

Patient placed on supine position with arm in 90° abduction with the help of a side table. Digital nerve bock anesthesia is used with 10 ml combination of (5 ml lidocaine 2%, 5 ml bupivacaine 0.25%).Co-amoxiclav (1.2gm) was given preoperatively. 1.2 mm K wire was passed into the head of proximal phalanx (acts as axial traction pin) and 1.2 mm k wire was passed into the middle phalanx (acts as hook pin). Both pins are bent to 90° on either sides. Hook pin is kept smaller than axial pin. At the ends of both the pins bend hooks are created. Traction was applied with the help of rubber bands application between these two hooks.

All patients were encouraged for early range of motion. Patients were followed weekly till K wire removal done at 4wks and pin tract care with light dressing. Radiological evaluation was done at 2^{nd} , 4^{th} , 6^{th} and 12^{th} wk. Visual analogue scale (VAS) for pain is used to determine the subjective satisfaction. PIP ROM and The Michigan hand questionnaire was used for evaluation of the results using the Suzuki Frame.

Results

Mean age of the study population is 40.93 years (Range 29-56yrs) and 75% patients were male. 50% among all patients were injured by accidents and 43.75% due to sports injury.5 of them injured index finger, 8 middle finger, 2 ring and 1 little finger. Preoperative VAS score was average 8.25(Range 7-9) which comes down to 0.5(Range 1-2) after 3months.

Average PIP ROM at 3month was 96.25° (Range 70° - 120°). At 3 month follow up Michigan Hand score shows average 86.31% (Range 71-94%).

Discussion:

Complex proximal interphalangeal joint (PIPJ) fracture dislocations are very difficult to manage with potential long-term sequelae including pain, joint stiffness, and functional loss. It

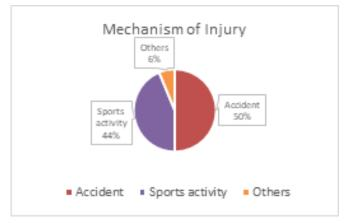

Figure 1: Mechanism Of injury

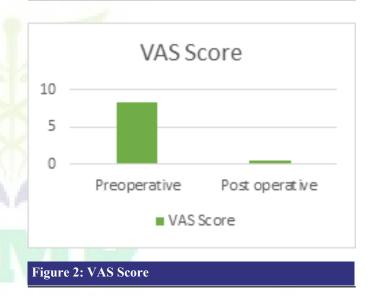

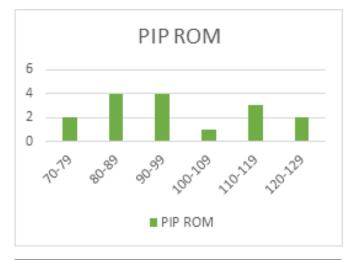

Figure 3: PIP ROM at 3month

Mukherjee et al; Clinical outcome of Proximal Interphalangeal Joint Fractures

Fable	Sable 1: Result Summery									
No.	Age	Sex	Mechanism of injury	Injured digit	Side	VAS score (pre op)	VASSco (post op)	PIPROM(at3month)	Michigan hand score	Compli- cations
1	38	F	Accident	Middle	R	9	0	100°	87%	None
2	29	М	Sports activity	Index	R	8	1	95°	90%	None
3	40	М	Sports activity	Ring	L	9	0	85°	82%	Pin tract infection
4	45	М	Accident	Middle	R	7	1	75°	79%	None
5	52	М	Accident	Middle	L	8	0	115°	90%	None
6	34	М	Sports activity	Index	R	8	0	120°	94%	None
7	27	F	Others	Little	R	9	2	70°	71%	None
8	47	Μ	Accident	Middle	L	7	1	85°	80%	None
9	56	М	Sports activity	Index	R	8	0	95°	88%	Pin tract infection
10	37	М	Accident	Middle	R	9	0	110°	91%	None
11	33	F	Accident	Middle	R	9	1	85°	81%	None
12	49	Μ	Sports activity	Ring	L	8	0	120°	94%	None
13	45	М	Accident	Index	R	8	0	110°	92%	None
14	41	F	Sports activity	Middle	R	8	1	95°	90%	None
15	33	М	Accident	Middle	L	9	1	85°	84%	None
16	49	М	Sports activity	Index	R	8	0	95°	88%	None

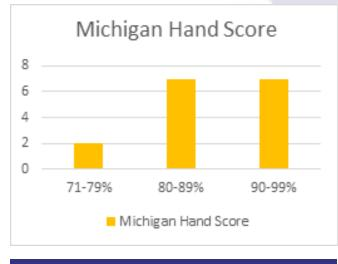

Figure 4: Michigan Hand Score at 3 mont h

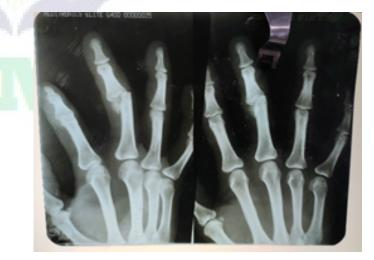

Figure 5: Pre Op

has been seen that fractures involving >30% of articular surface is at risk of instability and >50% involved fractures are nearly unstable. Though several treatment modalities exist, none of them can consistently produce satisfactory outcome. In this study the Suzuki frame described by Suzuki et.al in 1994 has been used as the treatment modality for PIPJ injury. For a fixator to be successful a congruent traction must be obtained by a continuous traction and/or translation. Salter et al.^[14] in 1981 proved that continuous active and passive movements is necessary in healing of hyaline cartilage. They concluded that, immobilization of any joint interfere with the normal distribution of synovial fluid and nutrition of articular car-

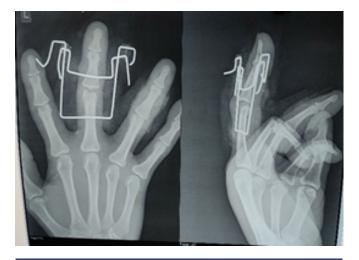

Figure 6: Post Op



Figure 7: 6 weeks follow up flexion

tilage. Stern et al.^[15] in 1991 concluded that ORIF can achieve anatomical reduction in some cases but should be approached cautiously. Blood supply of smaller fragments may get hampered from extensive soft tissue dissection leading to stiffness. Dynamic fixator can provide ligamentotaxis, maintaining the proper reduction of PIP joint fractures and give results which are radiologically and clinically comparable or even better than those obtained by ORIF. In present study post-operative average PIP ROM gained was 96.25° which is quite similar to Inanami et al.^[16] study over seven PIP joint fracture-dislocations with dynamic finger fixator, the average PIP joint ROM was 88 degrees in 21 months follow up. Allison,^[17] in 1996 reported average PIP joint ROM 77 degrees after treatment of 14 patients. Asal Fouad Galal Hegazy, Mahmoud Seddik, Hesham Safwat, Mohamed Negm and Ibrahem El-sebaey,^[18] did a similar study in 2016 where average PIP ROM was 93°. Average Michigan Hand Score in our study is 86.31% which is comparable with the study of Asal Fouad Galal Hegazy, Mahmoud Seddik, Hesham Safwat, Mohamed Negm and Ibrahem El-sebaey,^[18] where average score was 88%. Postoperative VAS score in our study is 0.5which is comparable with the study of B Chatterjee, D Kumar,^[19] where 91% patients pain score comes down to zero and others had 1-2.

Conclusion

Dynamic external fixator in the form of Suzuki Frame is a good technique to treat unstable PIP joint Fracture. It is inexpensive and quite easy to apply with the help of K-wires and rubber band. Concentric traction has been maintained with this technique results in healed fracture with acceptable postoperative range of motion. It can be conclude that Suzuki Frame has given very satisfactory results with a very low rate of complication.

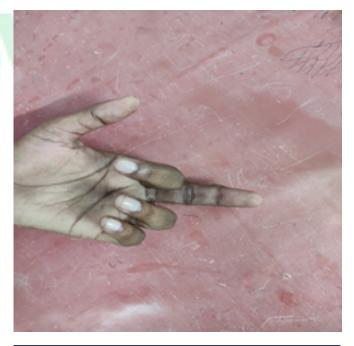

Figure 8: 6 weeks follow up extension

References

- Ng CY, Oliver CW. Fractures of the proximal interphalangeal joints of the fingers. J Bone Joint Surg. 2009;91(6):705– 712. Available from: https://dx.doi.org/10.1302/0301-620x. 91b6.21953.
- Calfee RP, Sommerkamp TG. Fracture–Dislocation About the Finger Joints. J Hand Surg. 2009;34(6):1140–1147. Available from: https://dx.doi.org/10.1016/j.jhsa.2009.04.023. doi:10.1016/j.jhsa.2009.04.023.
- Aladin A, Davis TR. Dorsal fracture dislocation of the proximal interphalangeal joint: a comparative study of percutaneous Kirschner wire fixation wire fixation versus open reduction and internal fixation. J Hand Surg Br. 2005;30(2):120–128. Available from: https://doi.org/10.1016/j.jhsb.2004.10.011.
- 4. Wolfe SW, Katz LD. Intra-articular impaction fractures of the phalanges. J Hand Surg. 1995;20(2):327–333. Available from: https://dx.doi.org/10.1016/s0363-5023(05)80035-8.
- Williams RMM, Kiefhaber TR, Sommerkamp TG, Stern PJ. Treatment of unstable dorsal proximal interphalangeal fracture/dislocations using a hemi-hamate autograft. J Hand Surg. 2003;28(5):856. Available from: https://dx.doi.org/10. 1016/s0363-5023(03)00304-6.
- Williams RMM, Hastings H, Kiefhaber TR. PIP Fracture/Dislocation Treatment Technique: Use of a Hemi-Hamate Resurfacing Arthroplasty. Tech Hand Up Extrem Surg. 2002;6(4):185–192. Available from: https://dx.doi.org/10.1097/00130911-200212000-00005.
- Eaton RG, Malerich MM. Volar plate arthroplasty of the proximal interphalangeal joint: A review of ten years' experience. J Hand Surg. 1980;5(3):260–268. Available from: https://dx.doi.org/10.1016/s0363-5023(80)80011-6.
- Agee JM. Unstable fracture dislocations of the proximal interphalangeal joint of the fingers: A preliminary report of a new treatment technique. J Hand Surg. 1978;3(4):386–389. Available from: https://dx.doi.org/10.1016/s0363-5023(78)80045-8.
- Ruland RT, Hogan CJ, Cannon DL, Slade JF. Use of Dynamic Distraction External Fixation for Unstable Fracture-Dislocations of the Proximal Interphalangeal Joint. J Hand Surg. 2008;33(1):19–25. Available from: https://dx.doi.org/10. 1016/j.jhsa.2007.07.018.
- Deshmukh SC, Kumar D, Mathur K, Thomas B. Complex fracture-dislocation of the proximal interphalangeal joint of the hand. J Bone Joint Surg. 2004;86-B(3):406–412. Available from: https://dx.doi.org/10.1302/0301-620x.86b3.14350.
- Suzuki Y, Matsunaga T, Sato S, Yokoi T. The Pins and Rubbers Traction System for Treatment of Comminuted Intraarticular Fractures and Fracture-Dislocations in the Hand. J Hand Sur. 1994;19(1):98–107. Available from: https://dx.doi.org/10. 1016/0266-7681(94)90059-0.

- Ruland RT, Hogan CJ, Cannon DL, Slade JF. Use of Dynamic Distraction External Fixation for Unstable Fracture-Dislocations of the Proximal Interphalangeal Joint. J Hand Sur. 2008;33(1):19–25. Available from: https://dx.doi.org/10.1016/ j.jhsa.2007.07.018.
- Chung KC, Pillsbury MS, Walters MR, Hayward RA. Reliability and validity testing of the Michigan Hand Outcomes Questionnaire. J Hand Sur. 1998;23(4):575–587. Available from: https://dx.doi.org/10.1016/s0363-5023(98)80042-7.
- Salter RB, Bell RS, Keeley FW. The Protective Effect of Continuous Passive Motion on Living Articular Cartilage in Acute Septic Arthritis. Clin Orthop Relat Res. 1981;&NA;(159):223– 247. Available from: https://dx.doi.org/10.1097/00003086-198109000-00031.
- Stern PJ, Roman RJ, Kiefhaber TR, McDonough JJ. Pilon fractures of the proximal interphalangeal joint. J Hand Sur. 1991;16(5):844–850. Available from: https://dx.doi.org/10. 1016/s0363-5023(10)80147-9.
- Inanami H, Ninomiya S, Okutsu I, Tarui T, Fujiwara N. Dynamic external finger fixator for fracture dislocation of the proximal interphalangeal joint. J Hand Sur. 1993;18(1):160–164. Available from: https://dx.doi.org/10. 1016/0363-5023(93)90265-5.
- Allison DM. Fractures of the Base of the Middle Phalanx Treated by a Dynamic External Fixation Device. J Hand Sur. 1996;21(3):305–310. Available from: https://dx.doi.org/10. 1016/s0266-7681(05)80190-1.
- Asal F, Galal H, Mahmoud S, Hesham S, Mohamed N. Treatment of Proximal Interphalangeal (PIP) Joint Fracture by Dynamic Kirschner Wire Fixator. Ortho & Rheum Open Access J. 2016;2(2):01–06.
- Chatterjee B, Kumar D. Suzuki Frame as a Treatment Modality for PIP Joint Fractures. JEBMH. 2020;7(2):87–91. Available from: https://dx.doi.org/10.18410/jebmh/2020/19.

Copyright: [©] the author(s), 2021. It is an open-access article distributed under the terms of the Creative Commons Attribution License (CC BY 4.0), which permits authors to retain ownership of the copyright for their content, and allow anyone to download, reuse, reprint, modify, distribute and/or copy the content as long as the original authors and source are cited.

How to cite this article: Mukherjee P, Saha A, Sarkar D. Study of Clinical outcome of Proximal Interphalangeal Joint Fractures Treated with Suzuki Frame. Asian J. Med. Res. 2021;10(1):8-12.

DOI: dx.doi.org/10.47009/ajmr.2021.10.1.OR2

Source of Support: Nil, Conflict of Interest: None declared.