Original Article

ISSN (0): 2347-3398; ISSN (P): 2277-7253

Mastoidale, Asterion and Porion (MAP) Triangle – The Determinant of Sexual Dimorphism

Pinki Kumari¹, Aman Kumar², Sanjeev Kumar³

¹Tutor, Department of FMT, IGIMS, Patna, Bihar, ²Prof & HOD, Department of FMT, IGIMS, Patna, Bihar, ³Associate Professor, Department of FMT, IGIMS, Patna, Bihar.

Abstract

Background: Sex determination is utmost important for forensic experts and Anthropological studies. **Aim:** The aim of this study is to compare cranial morphology between male and female skull using MAP Triangle. **Subjects and Methods:** A total of 100 adult dry skull (50male and 50 female) were used for study using a digital Vernier calliper. **Results:** The male parameters were significantly higher then female parameters with no significance difference in Right and Left side of male and female. **Conclusion:** The skull is most commonly site for sexual dimorphisms in human Skeleton and MAP Triangle can be additive value gender differentiation.

Keywords: MAP, Sexual dimorphism, Skull bone.

Corresponding Author: Dr. Pinki Kumari, Tutor, Department of FMT, IGIMS, Patna, Bihar.

Received: July 2019 **Accepted:** August 2019

Introduction

Sex refers to set of biological characteristic of an organism, which is linked to physical and physiological including reproduction anatomy. morphological characteristic of human skeleton amongst gender has been the interest of researchers. The increasing demand from medicolegal investigation of skeletal remains created a surge for more precise identification of gender attributes. In forensic science the identification of the skeletal remains starts from the determination of sex. The existence of sexual dimorphism in human skeletons and its importance in medicolegal investigations have long been acknowledged. Therefore, human skull is probably the most fascinating bone in the series. In the skull, the temporal bone is highly resistant to physical damage; thus it is commonly found as remainder in skeletons and is important for sex determination.

The reliability gender differentiation is almost 100% with entire skeleton, 92% using the skull alone, and 98% when skull combined with pelvis. Krogman and Iscan ¹Even though several postcranial elements have proven to be more effective in sex prediction, the skull still demonstrated the most dimorphic parts of the skeleton. ^[2] There are mainly four available methods of gender differentiation i.e. morphological, metrical, geometrical morphometries and molecular. Out of these bone morphology is the oldest. The sexual dimorphism in the human skull is grossly determined by certain factors like general size, nuchal crest, mastoid process, supraorbital ridges, mental eminence etc.

Paiva & Segre (2003) introduced an easy technique for sex determination starting from the temporal bone. The technique is based on the triangular area calculation obtained between the points Mastoidale, Asterion and Porion (MAP). They found significant differences in the area between the right and left mastoid triangle when comparing male and female skulls, but owing to the asymmetries present in the skulls, it is recommended to observe the value of the total area (adding right and left sides), which was also significant, so that when it is higher than or equal to 1447.40 mm2, the skull is diagnosed as male skull, and a value near to 1260.36 mm2 or less is indicative of female skull.

MAP is most studied method worldwide and the reports in this regards are available for different racial and ethnic groups. [4-12] The racial ethnic variation in the morphological characteristics of skull is obvious. Therefore, the aim of this study was to develop a sex determination technique using Mastoidale, Asterion and Porion triangle for north Indian population

Subjects and Methods

The study was conducted at Indira Gandhi Institute of Medical Sciences, Sheikhpura, Patna, using 100 fully ossified and dry adult human skulls (males=50 and Females=50). The study was approved by institutional research committee. A digital venire caliper and micro-tip pencil was used for carrying measurement. The following landmarks were marked -

Mastoidale- The most inferior point of mastoid process.

Kumari et al; Mastoidale, Asterion and Porion (MAP) Triangle

<u>Asterion</u> - Meeting point of lambdoid, Occipitomastoid and Parietomastoid sutures. And

<u>Porion</u> - Upper most lateral point of external acoustic meat us pore.

The mastoid triangle area was calculated by means of the Heron formula. According to the method described by De Paiva and Segre, the total area was calculated by adding the area obtained on each side.

The observed data was subjected statistical analysis using SPSS software version 10.

Results

The mean observed values of MOP triangle for the male skull was found to be 890 and 880 for the right and left side respectively. The mean observed values of MOP triangle for the female skull was found to be 820 and 790 for the right and left side respectively. (Graph-1)

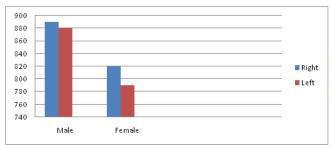

Graph 1: Mean measured values MOP triangle amongst gender

The MOP index amongst the gender was significantly different, but was comparable and non-significant for the right and left for the same gender.

Discussion

Determination of sex plays a key role for anatomists, anthropologists and forensic experts. Numerous techniques have been described for sex determination including clinical and radiological examination, anthropometry, growth charts, chromosomal analysis but anthropometric measurement of bone still remains supreme. [13-18] Cranial bone analysis whether morphometric or morphological have played an important role in sex determination.

Body size, proportions and architectural differences are the three primary biological differences amongst genders. [19] Males generally have more body mass index than females as they have more muscular and more weight of axial skeleton. Lots of studies were done for sex determination using skull for various parameters like foramen magnum, mastoid triangle, mastoid process, mandible and various lengths and landmarks. [20-21] The present study of sex determination using MAP Index showed, a significant difference between male and female parameters, with higher values for males. This was in consonance with the

previous study of Reichal et. al.; Galdames et. al.; and Gupta et.al.. In this study area of MAP triangle of male was found to be significantly higher than that of female.

Conclusion

The present research showed high level of sexual dimorphism and will be of immense help to forensic expert.

References

- W. M. Krogman and M. Y. Iscan, heHumanSkeletonin Forensic Medicine, Charles C.homas, Springield, Ill, USA, 1986.
- H. de Villiers, "Sexual dimorphism of the skull of the South African Bantu-speaking Negro," South African Journal of Science, vol. 64, pp. 118–124, 1968.
- L. A. Saavedra de Paiva and M. Segre, "Sexing the human skull throughthemastoidprocess," Revista do Hospital das Clinicas, vol.58,no.1,pp.15–20,2003.
- G. Boulinier, "La d' etermination du sexe des cr^o anes humains `
 al'aide des fonctions discriminantes," Bulletins et M' emoires de
 laSoci' et' ed'AnthropologiedeParis,vol.3,no.3-4,pp.301–316,1968.
- E. Defrise-Gussenhoven, "A masculinity-femininty scale based on a discriminant function," Acta Genetica et Statistica Medica, vol. 16, no. 2, pp. 198–208, 1966.
- E. Giles and O. Elliot, "Sex determination by discriminant function analysis of crania," American Journal of Physical Anthropology, vol.21, pp.53–68, 1963.
- J. A. Keen, "A study of the differences between male and female skulls," American Journal of Physical Anthropology, vol.8, no.1,pp. 65–79,1950.
- 8. M.SteynandM.Y.Is ,can, "Sexual dimorphismin the crania and mandibles of South African whites," Forensic Science International, vol. 98, no. 1-2, pp. 9–16, 1998.
- 9. K. Hanihara, "Sex diagnosis of Japanese skulls and scapulae by means of discriminant function," Journal of Anthropological Society of Nippon, vol.67, pp.21–27,1959.
- M. Y. Iscan, M. Yoshino, and S. Kato, "Sexual dimorphism in modern Japanese crania," American Journal of Human Biology, vol. 7, pp. 459–464, 1995.
- M. Y. Iscan and S. Ding, Sexual Dimorphism in the Chinese Cranium, International Association of Craniofacial Identification, Boca Raton, Fla, USA, 1995.
- Faerman M, et al. DNA Analysis reveals the sex of infanticide victims. Nature 1997;385:212.
- 13. 14 Harvey W. Effects of sex, race, heredity and disease on oral tissues. Dental Identification & Forensic Odontology, London, Henry Kimpton Publishers 1976:36-43.
- Hochmeister MN, et al. Confirmation of the identity of human skeletal remains using multiplex PCR amplification and typing kits. J Forensic Sci 1995: 40:701-5.
- Jarreta MBM. La prueba del ADN en Medicina Forense, 1st ed. Barcelona: Masson. 1999:342.
- 16. Sivagami AV, et al. A simple and cost-effective method for preparing DNA from the hard tooth tissue, and its use in polymerase chain reaction amplification of amelogenin gene segment for sex determination in an Indian population. Forensic Sci Int 2000;110:107-15.
- Stone AC, et al. Sex determination of ancient human skeletons using DNA. Am J Phys Anthropol 1996: 99:231-8.
- Hoymes LE and Iscan MY, "Determination of sex and race: accuracy and assumptions," in Reconstruction of Life from the Skeleton, M. Y. Iscan and K. A. R. Kennedy, Eds., pp. 53–94, Wiley-Liss, New York, NY, USA, 1989.
- Francesquini Jnr et al. Identification of sex using cranial base measurements. J Forensic Odontostomatol 2007;25:7-11.
- 20. Franklin D, Cardini A, Flavel A, Kuliukas A. Estimation of sex

Kumari et al; Mastoidale, Asterion and Porion (MAP) Triangle

- from cranial measurements in a Western Australian population. Forensic Science International 229 (2013) 158.e1–158.e8.
- C. N. Orish, B. C. Didia, and H. B. Fawehinmi. Sex Determination Using Inion-Opistocranium-Asterion (IOA) Triangle in Nigerians' Skulls. Anatomy Research International. 2014. Pp.1-6.
- Gopal Gupta, Manish B. Sinha and piyush Kumar. Sex Determination In North Indian Population Using Inion-Opistocranium -Asterion (Ioa) Triangle-A Research Study. 2019; 9; 5 pp-34-37.

Copyright: © the author(s), 2019. It is an open-access article distributed under the terms of the Creative Commons Attribution License (CC BY 4.0), which permits authors to retain ownership of the copyright for their content, and allow anyone to download, reuse, reprint, modify, distribute and/or copy the content as long as the original authors and source are cited.

How to cite this article: Kumari P, Kumar A, Kumar S. Mastoidale, Asterion and Porion (MAP) Triangle - The Determinant of Sexual Dimorphism. Asian J. Med. Res. 2019; 8(3):FM07-FM09.

DOI: dx.doi.org/10.21276/ajmr.2019.8.3.FM3

Source of Support: Nil, Conflict of Interest: None declared.

