Variations in the Median Cubital Vein: A Conceptual Review

Jakkula Akhil¹⁰¹, Yogesh Ashok Sontakke¹⁰², Dinesh V Kumar¹⁰³

¹Junior Resident, Department of Anatomy, Jawaharlal Institute of Postgraduate Medical Education & Research, Dhanvantri Nagar, Pondicherry, India, ²Additional Professor, Department of Anatomy, Jawaharlal Institute of Postgraduate Medical Education & Research, Dhanvantri Nagar, Pondicherry, India, ³Assistant Professor, Department of Anatomy, Jawaharlal Institute of Postgraduate Medical Education & Research, Dhanvantri Nagar, Pondicherry, India, ³Assistant Professor,

Abstract

The median cubital vein, connecting the basilic and cephalic veins in the cubital fossa, is used for routine clinical procedures such as phlebotomy, insertion of intravenous cannulas, critical investigations, cardiac angiography and stent placement. Numerous variations regarding the arrangement of the median cubital vein are mentioned in the literature, such as classical or N-type, M-type, I-type, absence of cephalic vein in the arm, doubled median cubital vein, median cubital vein as the venous arch. In majority of the population either classical type or N-type variation has been documented. Significant percentage of the population have an absence of median cubital vein, replaced by the median cephalic and median basilic veins. Geographical differences in frequencies of variations of the median cubital vein have also been documented. In the background of the clinical utility, it rises paramount importance for medical personnel to know about the anatomical variations of the cubital vein. Lack of awareness would incur needless harm and suffering to the patient and delay investigation and treatment modalities. Therefore, we intend to do a comprehensive review of the variations in the median cubital vein.

Keywords: Median cubital vein, Superficial veins of the forearm, Variations, Patterns.

Corresponding Author: Yogesh Ashok Sontakke, Additional Professor, Department of Anatomy, Jawaharlal Institute of Postgraduate Medical Education & Research, Dhanvantri Nagar, Pondicherry, India. E-mail: dryogeshas@gmail.com

Received: 30 August 2021	Revised: 18 November 2021	Accepted: 26 November 2021	Published: 20 December 2021
Introduction		5	al antebrachial cutaneous nerve. to the presence of perforating
present in the forearm and laterally and basilic vein runn vein (MCV) is a superficial arising from the cephalic v	asilic veins are the major veins arm; with cephalic vein running ning medially. The median cubital vein situated in the cubital fossa, ein of the forearm, distal to the d medially to drain into the basilic	deep vein anchoring to the also protected from the bra beneath by bicipital aponeur venepuncture. ^[3–5] Wrong ver	e bicipital aponeurosis and is achial artery and median nerve rosis, which acts as a guide to nepunctures can lead to bruising, ge. Therefore, MCV is of great
veins. ^[1] MCV is present in the bicipital aponeurosis, for	bined by a branch from the deep the superficial fascia, lying over ming the roof of the cubital fossa, artery and median nerve by the	by the donors and for the blo is also commonly used for the injections and insertion of co	ly utilised during blood donation ood transfusion to the patient. It he administration of intravenous cannulas. MCV is also utilised needed for diagnostic purposes
	is commonly used for venous		and interventional purposes such stent placement in the coronary

withdrawal of blood, also called venepuncture, a routine procedure required for obtaining blood samples for most investigations. MCV is specifically preferred over the cephalic vein and basilic vein despite the latter being superficially located. The cephalic vein tends to roll and slip during venepuncture and shares proximity to lateral antebrachial cutaneous nerve. Similarly, the basilic vein is located close to

fistulas, critical for haemodialysis in patients with chronic kidney disease.^[2,7]
Many variations of MCV were described in the literature in the past. There were several articles by the authors in different

arteries. MCV is also harvested for vascular graft. The cephalic

and basilic veins are essential for creating arteriovenous

countries worldwide to observe and analyse the variations of MCV and differences in frequencies of variations in respective geographical locations. In the background of such clinical importance, variations of MCV are to be well known to the doctors, nursing staff, phlebotomists and other health care personnel. In contrast, there appears a huge information gap with respect to this in the standard curriculum of medical training.

Subjects and Methods

The data was collected from PubMed and Google scholar databases published between 2008 and 2021 along with an article from 1994. The keywords used were 'median cubital vein' and 'variations,' 'median cubital vein' and 'patterns,' 'cubital fossa' and 'variations,' cubital fossa' and 'veins.' The articles in English, with full text were included. Articles in other languages and in English with abstract only were excluded.

Review

Methods used by various authors

Some studies demonstrated the venous arrangement of cubital fossa in human cadavers. Others observed the variations of the median cubital vein in living humans. The method of study in cadavers was by dissection, whereas in the living humans was with the help of tourniquet or sphygmomanometer cuff and handheld illuminator.

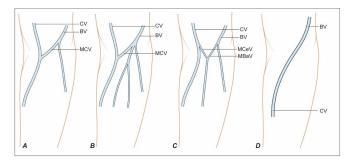

Figure 1: A,B: Usual pattern of median cubital vein -MCV joining cephalic and basilic veins (N-type or Htype); C: MCV replaced by median basilic and median cephalic veins (M-type or Y-type); D: Poor development of cephalic vein in the arm (BV: basilic vein, CV: cephalic vein, MCV: median cubital vein)

MCV Joins cephalic and basilic veins (N-type or H-type)

The most common presentation of the median cubital vein observed was typically described as classical or N-type or H-type arrangement [Figure1A,B],^[5] based on the pattern formed

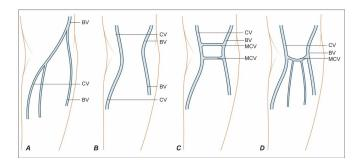

Figure 2: A: Poor development of cephalic vein in the arm; B: No communication betweenbasilic and cephalic veins (I-type or O-type); C: Double MCV; D: MCV as venous arch (BV: basilic vein, CV: cephalic vein, MCV: median cubital vein)

by the cephalic, median cubital and basilic veins. In the cubital fossa, the vein was found connecting both the superficial veins of the forearm, cephalic and basilic vein. The median cubital vein was found lying over the bicipital aponeurosis. This pattern has the least concerns concerning injury during clinical procedures such as phlebotomy. Vasudha et al. found the prevalence to be 96% in the living population and 88% in cadavers in a study conducted in India.^[7] In Japan, Mikuni et al. found it to be 83% in cadavers; Yamada et al. found it 56.7%.^[3,8] In India, Jiwane et al. found it to be 51% of the living population.^[9] Bekel et al. observed it to be 58.5% in the living in Ethiopia,^[10] Vucinic et al. found it to be 36.97% in Serbia.^[11] In India, Das et al. found it to be 29% in the living,^[12] Dhan et al. found it to be 28.75% in living and 25% in cadavers.^[13] In Brazil, it was found to be the least 9%.^[14] There were significant differences in the percentage of the population varying with geographical location. The prevalence ranged between 9% found in brazil to 96% found in India, as described in [Table 1].

MCV Replaced by median basilic and median cephalic veins (M-type or Y-type)

The median cubital vein was found absent in a significant proportion of the population worldwide. Instead, the vein was replaced by the median basilic and cephalic veins draining into the basilic and cephalic veins respectively, forming an M-type or Y-type pattern [Figure 1.C]. Some studies further classified them based on the veins draining into the median basilic and cephalic veins. The median vein of the forearm (MVF) was found in some populations in the midline of the forearm, which is divided into two veins at the cubital fossa, median basilic veins and median cephalic vein, which drained into basilic and cephalic vein in the arm. In the remaining population, the cephalic vein was divided into median basilic veins and median cephalic vein, which drained into basilic and

Akhil et al: Variations in Median Cubital Vein

Table 1: MCV joins cephalic andbasilic veins (N-type or H-type)						
Year	Author	Туре	Sample size	Country	Prevalence	
2019	Dhan et al.	Cadaveric & Liv- ing	100	India	C-25% L-28.75%	
2019	Das et al.	Living	396	India	L-29%	
2018	Pires et al.	Living	200	Brazil	L-9%	
2018	Bekel et al.	Living	800	Ethiopia	L-58.5%	
2017	Jiwane et al.	Living	300	India	L-51%	
2016	Vucinic et al.	Living	338	Serbia	L-36.97%	
2015	Lee et al.	Living	353	Korea	L-50.1%	
2014	Rababah et al.	Living	264	Jordanians	F-45.4% M-51.5%	
2013	Ukoha et al.	Living	270	Nigeria	L-28%	
2013	Vasudha et al.	Cadaveric & Liv- ing	250	India	C-88% L-96%	
2012	Mikuni et al.	Cadavers	128	Japan	C-83%	
2008	Yamada et al.	Cadavers	66	Japan	C-56.7%	
1994	Dharap et al.	Living	532	Malaysia	F-78.2% M-62.4%	

Table 2: MCV rent	aced by medianbasilic	and median cenha	lic veins (M-type	or V-type)

Year	Author	Туре	Sample size	Country	Prevalence
2019	Dhan et al.	Cadaveric & Liv- ing	100	India	C-35% L-35%
2019	Das et al.	Living	396	India	L-33.6%
2018	Pires et al.	Living	200	Brazil	L-25%
2018	Bekel et al.	Living	800	Ethiopia	L-8.9%
2017	Jiwane et al.	Living	300	India	L-39%
2016	Vucinic et al.	Living	338	Serbia	L-53%
2015	Lee et al.	Living	353	Korea	L-46.7%
2014	Rababah et al.	Living	264	Jordanians	F-16.6% M-18.2%
2013	Ukoha et al.	Living	270	Nigeria	L-33%
2013	Vasudha et al.	Cadaveric & Liv- ing	250	India	C-2% L-4%
2012	Mikuni et al.	Cadavers	128	Japan	-
2008	Yamada et al.	Cadavers	66	Japan	C-41.7%
1994	Dharap et al.	Living	532	Malaysia	F-11.5% M-18.8%

cephalic veins in the arm. As tabulated in table 2, Jiwane et al. in India found 39% of the population to have this variation which was a significant finding. Out of this, 11% showed the median vein of forearm bifurcating into median basilic veins and median cephalic vein, which subsequently drained into the basilic vein and accessory cephalic vein respectively. Rest, 28% population, had cephalic vein in the forearm bifurcating into median basilic veins and median cephalic vein, which drained into the basilic vein and accessory cephalic vein.^[9] Highest proportion was found in Serbia with 53% of the living population and in Korea with 46.7% of living.^[15] Higher proportions were also demonstrated in studies in Japan and three studies in India and their prevalence is 41.7%, 39%, 35% and 33.6% respectively.^[3,9,12,13] Lesser proportions were found in Jordan, Malaysia and they were around 16–18% and 11–18%.^[16,17] The least proportion was found in a study conducted in India, where it was 2–4%.^[7] These findings are significant with respect to the phlebotomy procedures. The newly trained doctors, nurses, phlebotomists should be aware of this variation being present in nearly 40% of the population,

Akhil et al: Variations in Median Cubital Vein

Sable 3: Poor development of cephalic vein in the arm						
Year	Author	Туре	Sample size	Country	Prevalence	
2019	Dhan et al.	Cadaveric & Liv- ing	100	India	-	
2019	Das et al.	Living	396	India	L-17.82%	
2018	Pires et al.	Living	200	Brazil	L-17%	
2018	Bekel et al.	Living	800	Ethiopia	L-14%	
2017	Jiwane et al.	Living	300	India	L-3%	
2016	Vucinic et al.	Living	338	Serbia	L-1.77%	
2015	Lee et al.	Living	353	Korea	L-2%	
2014	Rababah et al.	Living	264	Jordanians	F-13.6% M-5.3%	
2013	Ukoha et al.	Living	270	Nigeria	L-15%	
2013	Vasudha et al.	Cadaveric & Liv- ing	250	India	C-4%	
2012	Mikuni et al.	Cadavers	128	Japan	-	
2008	Yamada et al.	Cadavers	66	Japan	C-1.7%	
1994	Dharap et al.	Living	532	Malaysia	F-1% M-2.9%	

Table 4: No communication between basilic and cephalic veins (I-type or O-type)

Year	Author	Туре	Sample size	Country	Prevalence
2019	Dhan et al.	Cadaveric & Liv- ing	100	India	C-5% L-3.75%
2019	Das et al.	Living	396	India	L-4.3%
2018	Pires et al.	Living	200	Brazil	L-18%
2018	Bekel et al.	Living	800	Ethiopia	L-18.6%
2017	Jiwane et al.	Living	300	India	L-9.3%
2016	Vucinic et al.	Living	338	Serbia	L-5%
2015	Lee et al.	Living	353	Korea	L-1.1%
2014	Rababah et al.	Living	264	Jordanians	F-12.8% M-13.6%
2013	Ukoha et al.	Living	270	Nigeria	L-4.1%
2013	Vasudha et al.	Cadaveric & Liv- ing	250	India	C-4%
2012	Mikuni et al.	Cadavers	128	Japan	C-7%
2008	Yamada et al.	Cadavers	66	Japan	C-0%
1994	Dharap et al.	Living	532	Malaysia	F-7.3% M-8.8%

demanding caution during palpation of the veins. In lack of this understanding, repeated blind attempts at withdrawing blood from the median cubital vein would prove unsuccessful, causing unnecessary pain and discomfort to the patient.

Poor development of cephalic vein in the arm

Many studies across the world have demonstrated the absence of cephalic vein in the arm or poorly developed cephalic vein in a small percentage of the population [Figure 1.D, 2.A]. They found basilic vein in the forearm in most of these variations. They observed one of the types where the cephalic vein of the forearm drained into basilic vein in the cubital fossa, which continued in the arm along with a rudimentary cephalic vein in the arm. Another type showed a complete absence of the cephalic vein in the forearm. As observed in table 3, the highest proportion among all studies was documented by Das et al. in India where it was 17.82%,^[12] followed by Brazil where it was 17%.^[14] Further higher proportions were found in Nigeria, Ethiopia and Jordan to be 15%,14% and 5–13.6% respectively.^[10,16,18] Lesser proportions were found in

Academia Anatomica International | Volume 4 | Issue 2 | July-December 2021

Akhil et al: Variations in Median Cubital Vein

Table 5: Doul	Cable 5: Double MCV						
Year	Author	Туре	Sample size	Country	Prevalence		
2019	Dhan et al.	Cadaveric & Liv- ing	100	India	C-20% L-20%		
2019	Das et al.	Living	396	India	L-16.9%		
2018	Pires et al.	Living	200	Brazil	L-0%		
2018	Bekel et al.	Living	800	Ethiopia	-		
2017	Jiwane et al.	Living	300	India	0.3%		
2016	Vucinic et al.	Living	338	Serbia	L-2.95%		
2015	Lee et al.	Living	353	Korea	-		
2014	Rababah et al.	Living	264	Jordanians	F-0% M-1.1%		
2013	Ukoha et al.	Living	270	Nigeria	-		
2013	Vasudha et al.	Cadaveric & Liv- ing	250	India	-		
2012	Mikuni et al.	Cadavers	128	Japan	C-11%		
2008	Yamada et al.	Cadavers	66	Japan	-		
1994	Dharap et al.	Living	532	Malaysia	F-0% M-0.6%		

Table 6: MCV as venous arch

Year	Author	Туре	Sample size	Country	Prevalence
2019	Dhan et al.	Cadaveric & Liv- ing	100	India	-
2019	Das et al.	Living	396	India	-
2018	Pires et al.	Living	200	Brazil	3%
2018	Bekel et al.	Living	800	Ethiopia	
2017	Jiwane et al.	Living	300	India	0.03%
2016	Vucinic et al.	Living	338	Serbia	
2015	Lee et al.	Living	353	Korea	-
2014	Rababah et al.	Living	264	Jordanians	F-11.4% M-9.8%
2013	Ukoha et al.	Living	270	Nigeria	-
2013	Vasudha et al.	Cadaveric & Liv- ing	250	India	-
2012	Mikuni et al.	Cadavers	128	Japan	-
2008	Yamada et al.	Cadavers	66	Japan	-
1994	Dharap et al.	Living	532	Malaysia	F-2% M-6.5%

other studies from India, Korea, Serbia and Malaysia and they amount to 3–4%, 2%, 1.77% and 1–3% respectively,^[7,9,11,15,17] Least was found in Japan and it was only 1.7%.^[3]

No communication between basilic and cephalic veins (I-type or O-type

Surprisingly in some percentage of the population, there was no communication between the basilic and cephalic veins in the cubital fossa or anywhere in the arm or forearm, called Itype or O-type [Figure 2.B]. In these individuals, the basilic and cephalic veins were found running parallelly all along their course in the forearm and arm. Eventually, the cephalic vein was found draining into the axillary vein. I-type is a significant finding to be borne in the minds of health care workers during repeated failures in blood sampling or accessing the median cubital vein. From the above mentioned facts, we could envisage that blind changing of the phlebotomy site, in the middle of the cubital fossa, during situations where the vein could not be palpated/visualised would not help and rather would delay the investigation or treatment. It was found

Academia Anatomica International | Volume 4 | Issue 2 | July-December 2021

in 18.6% population in Ethiopia, 18% in Brazil, 12–13% in Jordan, 9.3% in India, 7% in a study in Japan, 7–8% in Malaysia, 5% in Serbia, 4% in Nigeria, least in Korea and another study of Japan to be 1% and 0% respectively, as described in [Table 4]. [3,8-11,14-18]

Double MCV

Rarely two median cubital veins were found by some authors in the world (Fig.2.C). Prevalence, as tabulated in table 5, was found to be as high as 20% and 16% in India observed by Dhan and Das respectively,^[12,13] 11% in Japan, 1.1% in males in Jordan, 0.6% in males in Malaysia, 0.3% in another study in India, 0% in Brazil.^[8,9,14,16,17] Caution is advised, especially when cannulating the median cubital vein, for invasive procedures such as cardiac angiography and angioplasty with stent placement.

MCV as venous arch

In a small percentage of the population, the median cubital vein was found to be present as a venous arch in the cubital fossa, with convexity facing downwards [Figure 2.D]. Prevalence was observed in table 6 as 11% in females of Jordan, 9.8% in males of Jordan, 3% in Brazil, 2% in Malaysia, 0.03% in India.^[9,14,16,17]

Conclusion

The variations of the median cubital vein are of utmost importance because of the routine procedures and important clinical investigatory methods that require access to the median cubital vein. Majority of the population has the classical or N-type pattern of the median cubital vein arising from the cephalic vein and draining into the basilic vein. Around 40% population do not have median cubital vein, instead they have median cephalic and median basilic veins. Around 10% have no communication between cephalic and basilic veins. Rarely cephalic vein can be absent in the arm or double median cubital vein or median cubital vein as venous arch can be found. Therefore, thorough knowledge of the variations must be incorporated into the curriculum of training the healthcare workers.

References

- Susan S, editor. In: Gray's Anatomy: The anatomical basis of clinical practice. London, UK: Elsevier Limited; 2021. page 951.;.
- Bhat N, Bhat K, Souza D, Kotian AS, R S. Additional muscle slip of bicipital aponeurosis and its anomalous relationship with the median cubital vein. Sultan Qaboos Univ Med J. 2017;17(1):103–105. Available from: https://doi.org/10. 18295/squmj.2016.17.01.018.
- 3. Yamada K, Yamada K, Katsuda I, Hida T. Cubital fossa venipuncture sites based on anatomical variations and relationships of cutaneous veins and nerves. Clin Anat.

2008;21(4):307–313. Available from: https://doi.org/10.1002/ ca.20622.

- Lew K. 3.05 Blood Sample Collection and Handling [Internet]. In: Pawliszyn J, editor. Comprehensive Sampling and Sample Preparation. Oxford: Academic Press; 2012 [cited 2021 Oct 15]. page 95–121;.
- Sontakke Y. In: Textbook Of Human Anatomy With Color Atlas And Clinical Integration Volume 1 Upper Limb. New Delhi: CBS; 2021. page 106–9.;.
- Newman BH, Pichette S, Pichette D, Dzaka E. Adverse effects in blood donors after whole-blood donation: a study of 1000 blood donors interviewed 3 weeks after whole-blood donation. Transfusion. 2003;43(5):598–603. Available from: https://doi. org/10.1046/j.1537-2995.2003.00368.x.
- Vasudha TK. A study on superficial veins of upper limb. Natl J Clin Anat. 2013;2(4):204–208. Available from: http: //dx.doi.org/10.1055/s-0039-3401727.
- Mikuni Y, Chiba S, Tonosaki Y. Topographical anatomy of superficial veins, cutaneous nerves, and arteries at venipuncture sites in the cubital fossa. Anat Sci Int. 2013;88(1):46–57. Available from: https://doi.org/10.1007/s12565-012-0160-z.
- Jiwane S, Gajbhiye V, Jiwane R. Variation in patterns of superficial vein of cubital fossa. Int J Med Res Rev. 2017;5(12):976–81. Available from: https://doi.org/10.17511/ ijmrr.2017.i12.02.
- Bekel AA, Bekalu AB, Moges AM, Gebretsadik MA. Anatomical variations of superficial veins pattern in cubital fossa among north west Ethiopians. Anat J Afr. 2018;7(2):1238–1243. Available from: https://doi.org/10.4314/aja.v7i2.174144.
- Vučinić N, Erić M, Macanović M. Patterns of superficial veins of the middle upper extremity in Caucasian population. J Vasc Access. 2016;17(1):87–92. Available from: https://doi.org/10. 5301/jva.5000429.
- Das M, Jahan S, Pankaj P, Sah G. An observational study of pattern of superficial cubital veins among students of Rama university. Int J Anat Res. 2019;7(2):6835–6840. Available from: http://dx.doi.org/10.16965/ijar.2019.238.
- Dhan M, Suman S, Kumar S, Sinha S, Singh N. Observation on the Anatomical Patterns of Superficial Cubital Veins in the Population of Mithilanchal. IOSR J Dent Med Sci. 2019;18(11):30–35.
- Pires L, Ráfare AL, Peixoto BU, Pereira T, Pinheiro D, Siqueira M, et al. The venous patterns of the cubital fossa in subjects from Brazil. Morphologie. 2018;102(337):78–82. Available from: https://doi.org/10.1016/j.morpho.2018.02.001.
- Lee H, Lee SH, Kim SJ, Choi WI, Lee JH, Choi IJ. Variations of the cubital superficial vein investigated by using the intravenous illuminator. Anat Cell Biol. 2015;48(1):62–65. Available from: https://dx.doi.org/10.5115/acb.2015.48.1.62.
- Rababah E, Albustami F, Tarawneh I. Pattern of Superficial Venous Arrangement in the Cubital Fossa of Adult Jordanians. Jordan Med J. 2014;48(4):269–74. Available from: http://dx. doi.org/10.12816/0025077.
- Dharap AS, Shaharuddin MY. Patterns of superficial veins of the cubital fossa in Malays. Med J Malaysia. 1994;49(3):239– 241.
- 18. Ukoha U, Oranusi C, Okafor J, Ogugua P, Obiaduo A. Patterns of superficial venous arrangement in the cubital fossa of adult

Academia Anatomica International | Volume 4 | Issue 2 | July-December 2021

Nigerians. Niger J Clin Pract. 2013;16(1):104–109. Available from: https://doi.org/10.4103/1119-3077.106777.

Copyright: [©] the author(s), 2021. It is an open-access article distributed under the terms of the Creative Commons Attribution License (CC BY 4.0), which permits authors to retain ownership of the copyright for their content, and allow anyone to download, reuse, reprint, modify, distribute and/or copy the content as long as the original authors and source are cited.

How to cite this article: Akhil J, Sontakke YA, Kumar DV. Variations in the Median Cubital Vein: A Conceptual Review. Acad. Anat. Int. 2021;4(2):23-29.

DOI: dx.doi.org/10.21276/aanat.2021.7.2.5

Source of Support: Nil, Conflict of Interest: None declared.