# Spinal Anaesthesia for Laparoscopic Appendectomy - Single Center Pilot Study

Bhagyashree Shivraj Almaji 10 1, Prakash R. Dhumal 10 2, Pradnya Milind Bhalerao 10 3

<sup>1</sup>Senior Resident, Department of Anaesthesiology, Government Medical College, Miraj, Maharashtra, India, <sup>2</sup>Assistant Professor, Department of Anaesthesiology, Government Medical College, Miraj, Maharashtra, India, <sup>3</sup>Professor and Head, Department of Anaesthesiology, Government Medical College, Miraj, Maharashtra, India.

# **Abstract**

Background: Appendectomy is commonly performed by laparoscopic method now-a-days because of its promising benefits over open method. The most commonly used and preferred mode of anaesthesia for laparoscopic abdominal surgeries is general anaesthesia with intubation and positive pressure ventilation. Studies regarding use of regional anaesthesia for laparoscopic abdominal surgeries are very limited. Therefore, this study was designed to conduct laparoscopic appendectomy with spinal anaesthesia as the first choice with contention that it can be better alternative to general anaesthesia. Subjects and Method: This was a single center pilot study conducted with permission and approval of institutional ethical committee. 100 patients with ASA grade I and II belonging to age group 18 to 60 years diagnosed with acute appendicitis undergoing laparoscopic appendectomy were enrolled. Standard spinal anaesthesia procedure was carried out using 0.5% hyperbaric injection bupivacaine intrathecally. Injection ketamine 0.25 mg/kg injected intravenously just before pneumoperitoneum in view of management of shoulder pain. Conversion of procedure to general anaesthesia and open surgical method, relief of shoulder pain, hemodynamic changes, postoperative complications, postoperative pain and postdural puncture headache were recorded and analysed. Result: The appendectomy procedure was completed laparascopically in 94 patients while only 6 patients required conversion to open method due to surgical factors. None of the patients had any cardiopulmonary complication except bradyarrythmia in 4 and transient hypotension in 10 patients which were managed successfully. No one needed conversion to general anaesthesia.5 patients complained about mild right shoulder pain. None of the patients complained about postdural puncture headache, postoperative nausea and vomiting. Only 3 patients required rescue analgesia postoperatively within 2 hours. Conclusion: Spinal anaesthesia using 0.5% hyperbaric bupivacaine and injection ketamine 0.25 mg/kg intravenously provided effective anaesthesia for laparoscopic appendectomy. It can be considered as a better alternative for general anaesthesia with minimal complications.

Keywords: Laparoscopic Appendectomy, Spinal Anaesthesia, General Anaesthesia, Ketamine, Appendicitis

**Corresponding Author:** Bhagyashree Shivraj Almaji, Senior Resident, Department of Anaesthesiology, Government Medical College, Miraj, Maharashtra, India.

E-mail: bhagyashreealmajidr@gmail.com

Received: 04 December 2020 Revised: 13 January 2021 Accepted: 20 January 2021 Published: 30 March 2021

#### Introduction

One of the most common causes of acute abdomen is acute appendicitis. [1,2] The standard treatment for acute appendicitis was open appendectomy. But nowadays it has been gradually replaced by laparoscopic method after Semm introduced it in 1983. [3,4] The development of laparoscopic surgery has revolutionised surgical branch. It is being considered as gold standard due to certain benefits like reduced bleeding, decreased infectious complication, less postoperative surgical and pulmonary complications, earlier recovery, shortened length of hospital stay. [5] Laparoscopic surgeries are traditionally performed under general anaesthesia with endotracheal intubation to take care of possibility of aspiration and respiratory embar-

rassment due to induction of pneumoperitoneum. [6,7]

Recent evidences suggest that regional anaesthesia can play a significant role in the care of patients undergoing laparoscopic surgeries. [8] Spinal anaesthesia is minimally invasive anaesthetic technique that has significantly lower morbidity and mortality rates. Spinal anaesthesia has many advantages over general anaesthesia as the patient is conscious and responsive at the end of the surgery, better level of analgesia due to effect of neuraxial block, no polypharmacy and total muscle relaxation with good operative condition. Patient tend to ambulate earlier. [9,10] It also protects against side effects and potential complications of general anaesthesia along with uneventful postoperative recovery. [7]

Despite of these advantages, majority of surgeons still prefer general anaesthesia for laparoscopic appendectomy. Most of the textbooks and publications cite "general anaesthesia is the only anaesthetic option" for laparoscopic abdominal surgeries. There are some studies and reports of laparoscopic surgeries being performed successfully under regional anaesthesia in selected patients in recent times. [8–10] So our primary objective is to design a pilot study considering spinal anaesthesia as a preferred mode for laparoscopic appendectomy.

# Subjects and Methods

This single center study was conducted in tertiary care center, Government Medical College Miraj. Institutional ethical committee approved this as a pilot study. We enrolled 100 patients with American Society of Anaesthesiologists grade I and II diagnosed with acute appendicitis undergoing laparoscopic appendectomy. Age group selected was 18 to 60 years of either sex. The exclusion criteria for the study were as follow: patients having contraindication to spinal anaesthesia like any skin infection at injection site, bleeding disorders or history of any drug consumption causing it, refusal for spinal anaesthesia procedure, history of any allergy or hypersensitivity to local anaesthetics, severe back pain or any spinal deformity.

All the patients were informed about the possibility of conversion to general anaesthesia technique intraoperatively at any point of time depending upon conditions like discomfort or persistent pain despite of adequate analgesia and sedation. Detailed written informed consent was taken during preanaesthetic evaluation and spinal anaesthesia procedure was explained.

On the day of the surgery, consent was checked. Routine monitors like pulse oximetry, electrocardiograph monitor, non-invasive blood pressure cuff, end tidal carbon dioxide were attached and all the baseline vital parameters recorded. Ringer lactate crystalloid fluid started via peripheral vein with 18 gauge intravenous catheter. Premedication like Injection ondensetron 0.1mg/kg as an antiemetic, injection midazolam 0.02mg/kg, injection pentazocine 0.3 mg/kg as anxiolytics, injection glycopyrolate 4 mcg/kg as antisialogouge given intravenously.

After taking all aseptic precautions standard spinal anaesthesia procedure was carried out with 25 gauge Quincke spinal needle, with patient in right lateral position with midline approach in L3-L4 interspace. After successful aspiration of clear cerebrospinal fluid 0.5% hyperbaric injection bupivacaine was injected intrathecally. The intrathecal dosage was determined considering patients' height, weight, age and target sensory level of anaesthesia (T4). The patient was turned to supine position after 20 seconds. The sensory block level

was tested by pinprick using 24 gauge blunt hypodermic needle and Bromage scale (0 = no motor blockade, 1 = unable to raise extended legs, 2 = unable to flex knees, 3 = unable to flex ankle) was used to assess motor blockade in consideration of our target sensory level of anaesthesia (T4) and complete abdominal muscle relaxation. Injection ketamine 0.25 mg/kg was given intravenously just before the start of pneumoperitoneum for right shoulder pain. Surgeons were requested to apply minimum possible intra-abdominal pressure for CO2 pneumoperitoneum. If any patient experienced discomfort or pain, additional dose of injection ketamine was repeated.

Hypotension was considered when there was >20% fall in systolic blood pressure compared to preanaesthetic level or systolic blood pressure <90 mm Hg. It was treated with bolus IV fluids 100-200 ml and injection Mephentermine. Bradycardia was treated when heart rate was less than 50 with 0.6 mg of injection atropine. Side effects and complaints of all patients were recorded (e.g. hypotension, nausea, vomiting, referred right shoulder pain, abdominal discomfort). Pain score was assessed for 2 hours postoperatively as after particular time spinal anaesthesia wear off. Visual analogue scale (0 = no pain, 10 = worst pain) was used for pain scoring. Injection diclofenac was used as rescue analgesia if required.

# Result

**Statistical analysis**: Statistical software MS Excel was used to analyse data.MS Excel and MS word was used to obtain graphical representation of data such as bar diagram.

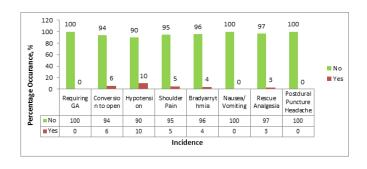

The neuroaxial anaesthesia procedure was successfully performed in all patients included in study. No patient experienced any problem while injecting anaesthetic drug intrathecally. An effective sensory blockade upto T4 level were obtained in all patients with excellent surgical condition. Laparoscopic procedure for appendectomy was performed successfully in all except 6 patients under spinal anaesthesia with no one requiring conversion to general anaesthesia. Because of surgical factors 6 patients out of 100 required conversion to open appendectomy procedure under spinal anaesthesia only.

Hemodynamic changes were minimal and insignificant. Hypotension was seen in 10 patients who were successfully managed with bolus intravenous fluid and injection Mephentermine 0.6 mg bolus doses. Bradyarrythmia was seen in 4 patients who were managed by injection atropine. During study only 5 patients complained about shoulder tip pain, managed effectively with repeat dose of injection ketamine 0.25 mg/kg according to VAS pain score with maximum dose upto 1 mg/kg.

None of the patients complained about postoperative nauseavomiting. Only 3 patients were required rescue analgesia, injection diclofenac 75 mg intramuscularly within 2 hours postoperatively. No one complained about postdural puncture headache.

#### Discussion

During laparoscopic surgeries, pneumoperitoneum is created with insufflation of carbon dioxide and trendelenburg position is given for better visualization of operative field. This may cause upward displacement of diaphragm and respiratory embarrassment. Stretching of peritoneum and collection of blood or fluid under diaphragm cause diaphragmatic irritation and discomfort. As the diaphragm is supplied by phrenic nerve, pain is referred to shoulder due to common root value C3, C4, and C5. [6–10]

General anaesthesia, as the only suitable and preferred mode of anaesthesia for laparoscopic procedures, was concept of the past. [6] General anaesthesia has its own disadvantages such as sore throat, pressor response to intubation, stress hormone release, postoperative nausea and vomiting, inadequate postoperative analgesia. [4–7] Regional anaesthesia was not considered as suitable anaesthetic technique for laparoscopic surgeries until now because of risk of aspiration, respiratory embarrassment due to CO2 pneumoperitoneum and shoulder tip pain. [11–14] Some reports and studies of regional anaesthesia being used for laparoscopic surgeries are documented. There are studies supporting growing evidences that patients of ASA grade I and II without any pre-existing respiratory disease can tolerate laparoscopic procedures very well without any complications under regional anaesthesia. [15–19]

The major goals of anaesthetic management in laparoscopic surgeries should be adequate analgesia and muscle relaxation, management of pneumoperitoneum and shoulder pain, provision of better postoperative analgesia to avoid deterioration of respiratory mechanics and early ambulation. Spinal anaesthesia fulfils all above criteria and thus it can be considered as suitable alternative to general anaesthesia for laparoscopic surgeries with specific considerations. [20–22]

Major concerns with spinal anaesthesia are possible respiratory embarrassment because of paralysis of the primary expiratory muscles, proper management of shoulder pain and discomfort because of carbon dioxide pneumoperitoneum along with hemodynamic stability. The respiratory mechanism remains intact under regional anaesthesia. The main inspiratory muscle diaphragm remains unaffected which allows patients to adjust minute ventilation without any significant changes in ventilatory parameters or CO2 level. [8] Pneumoperitoneum-induced shoulder pain is the most distressing and one of the leading cause of conversion of regional anaesthesia to general anaesthesia. [17,18] Several studies have been conducted for relief of distressing shoulder pain associated with laparoscopic surgery under spinal anaesthesia. [23–26].

This study was designed as a pilot study, which would provide indications regarding safety and efficacy of spinal anaesthesia with 0.5% hyperbaric injection bupivacaine in patients undergoing laparoscopic appendectomy. [6–8].

The spinal anaesthesia procedure was carried out in right lateral position in L3-L4 interspace to avoid accidental injury to the spinal cord. To obtain adequate sensory level (T4), spinal hyperbaric drug was spreaded to affect most of cord segments responsible for sympathetic outflow. As ASA I and II grade patients were included in the study, hemodynamics were well maintained without any circulatory or respiratory depression. [9–12]

Most common problem in laparoscopic surgeries, shoulder tip pain occurred in 5 out of 100 patients. It was managed with injection ketamine 0.25 mg/kg (maximum upto 1 mg/kg) just before the start of pneumoperitoneum. [13–15] Avoidance of extreme trendelenburg position and tilt, so blood and irritant fluids won't run to irritate diaphragm, low intra-abdominal carbon dioxide pressure during pneumoperitoneum are the reasons for lower incidence.

None of the patients required general anaesthesia at any time during study. 6 out of 100 patients required conversion to open surgical method because of surgical factors. None of the patients complained about postoperative nausea-vomiting. Only 3 instead of 4 patients required rescue analgesia, managed with injection diclofenac 75 mg intramuscularly. Patients were monitored for postdural puncture headache postoperatively with proper post spinal anaesthesia care. None complaint was recorded.

# Conclusion

Our pilot study concluded that spinal anaesthesia can be considered as safe and better alternative to general anaesthesia for laparoscopic appendectomy. Spinal anaesthesia technique provide adequate level of sensory blockade with good muscle relaxation, adequate postoperative analgesia; prevent deterioration of respiratory mechanics and allow early ambulation. Distressing event of shoulder tip pain, which was taken care of by injection ketamine, was feasible for relief during

laparoscopic appendectomy under spinal anaesthesia. Hemodynamic stability was well maintained by careful monitoring. This study had several limitations. This observational study was done in very small population. There was no control group or placebo for comparison.

#### Acknowledgment

I take this opportunity to express my heartiest gratitude and reverence towards **Dr. Pradnya Bhalerao**, MD, Professor and Head Of The Department Of Anaesthesiology and **Dr. Prakash Dhumal**, MD, Assistant Professor Department Of Anaesthesiology, Government Medical College Miraj for their guidance and constant encouragement throughout, without which this work would not have been completed.

I owe my special thanks to **Dr. Subodh Ugane**, MS, Associate Professor and Unit Head, Department of Surgery Government Medical College Miraj and team for their Support. I am very thankful to OT staff and patients included in this study.

I wish to thank my family for their undivided support.

# References

- 1. Buckius MT, Mcgrath B, Monk J, Grim R. Changing epidemiology of acute appendicitis in the United States: study period 1993-2008. J Surg Res. 2012;175:185–190. Available from: https://doi.org/10.1016/j.jss.2011.07.017.
- Kong VY, Bulajic B, Allorto NL, Handley J, Clarke DL. Acute Appendicitis in a Developing Country. World J Surg. 2012;36(9):2068–2073. Available from: https://dx.doi.org/10. 1007/s00268-012-1626-9.
- 3. Lee JH, Park YS, Choi JS. The epidemiology of appendicitis and appendectomy in South Korea: national registry data. J Epidemiol. 2010;20(2):97–105. Available from: https://doi.org/10.2188/jea.je20090011.
- 4. Li X, Zhang J, Sang L, Zhang W, Chu Z, Li X. Laparoscopic versus conventional appendectomy a meta-analysis of randomized controlled trials. BMC Gastroenterol. 2010;10:129. Available from: https://doi.org/10.1186/1471-230x-10-129.
- Masoomi H, Mills S, Dolich MO, Ketana N, Carmichael JC, Nguyen NE. Comparison of outcomes of laparoscopic versus open appendectomy in adults: data from the Nationwide Inpatient Sample(NIS). J Gastrointest Surg. 2011;15(12):2226– 2231. Available from: https://doi.org/10.1007/s11605-011-1613-8.
- Imbelloni LE, Fornasari M, Fialho JC, Sant'Anna R, Cordeiro JA. General Anesthesia versus Spinal Anesthesia for Laparoscopic Cholecystectomy. Braz J Anesthesiol. 2010;60(3):217–227. Available from: https://dx.doi.org/10.1016/s0034-7094(10)70030-1.
- Ozgun H, Kurt MN, Kurt I, Cevikel MH. Comparison of local, spinal and general anesthesia for inguinal herniorrhaphy. Eur J Surg. 2002;168:455–464. Available from: https://doi.org/10. 1080/110241502321116442.

- 8. Ali Y, Elmasry MN, Negmi H, Ouffi HA, Fahad B, Rahman SA. The feasibility of spinal anesthesia with sedation for laparoscopic general abdominal procedures in moderate risk patients. Middle East J Anesthesiol. 2008;19:1027–1066.
- Singh RK, Saini AM, Goel N, Bisht D, Seth A. Major laparoscopic surgery under regional anesthesia: A prospective feasibility study. Med J Armed Forces India. 2015;71(2):126–131. Available from: https://dx.doi.org/10.1016/j.mjafi.2014.12.010.
- Tzovaras G, Fafoulakis F, Pratsas K, Georgopoulou S, Stamatiou G, Hatzitheofilou C. Laparoscopic cholecystectomy under spinal anesthesia. Surg Endosc. 2006;20(4):580–582. Available from: https://dx.doi.org/10.1007/s00464-005-0405-1.
- 11. Narchi P, Benhamou D, Fernandez H. Intraperitoneal local anaesthetic for shoulder pain after day-case laparoscopy. Lancet. 1991;338:1569–1570. Available from: https://dx.doi.org/10.1016/0140-6736(91)92384-e.
- Bhatia T, Bhatia J. Intrathecal dextmedetomidine to reduce shoulder tip pain in laparoscopic cholecystectomies under spinal anesthesia. Anesth Essays Res. 2015;9(3):320–325. Available from: https://dx.doi.org/10.4103/0259-1162.158010.
- Reves JG, Glass P, Lubarsky DA, Mcevoy MD, Martinez-Ruiz R. Intravenous Anaesthetics In:Miller Anaesthesia.7th. RD:Philadelphia M, editor. Elsevier Churchill Livingstone; 2009.
- Koruk S, Mizrak A, Gul R, Kilic E, Yendi F, Oner U. Dexmedetomidine–ketamine and midazolam–ketamine combinations for sedation in pediatric patients undergoing extracorporeal shock wave lithotripsy: a randomized prospective study. J Anesth. 2010;24(6):858–863. Available from: https://dx.doi.org/10.1007/s00540-010-1023-1.
- 15. Kohrs R, Durieux ME. Ketamine: teaching an old drug new tricks. Anesth Analg. 1998;87(5):1186–1193. Available from: https://doi.org/10.1097/00000539-199811000-00039.
- Phukan A, Pathak DG, Singha LC, Baruah A, Nath R. Laparoscopic Gynaecological Procedures Under Spinal Anaesthesia
  Using Dexmedetomidine Infusion For Sedation: A Feasibility Study. JEBMH. 2016;5(64):4578–4581. Available from: https://dx.doi.org/10.14260/jemds/2016/1043.
- 17. van Zundert AAJ, Stultiens G, Jakimowicz JJ, Peek D, van der Ham WGJM, Korsten HHM, et al. Laparoscopic cholecystectomy under segmental thoracic spinal anaesthesia: a feasibility study. Br J Anaesth. 2007;98(5):682–686. Available from: https://dx.doi.org/10.1093/bja/aem058.
- Gautam B. Spinal anaesthesia for laparoscopic cholecystectomy: a feasibility and safty study. Kathmandu Univ Med J. 2009;7(28):360–380. Available from: https://doi.org/10.3126/kumj.v7i4.2755.
- Jun GW, Kim MS, Yang HJ, Sung TY, Park DH, Cho CK, et al. Laparoscopic appendectomy under spinal anesthesia with dexmedetomidine infusion. Korean J Anesthesiol. 2014;67(4):246. Available from: https://dx.doi.org/10.4097/ kjae.2014.67.4.246.
- 20. Bhana N, Goa KL, McClellan KJ. Dexmedetomidine. Drugs. 2000;59(2):263–268. Available from: https://dx.doi.org/10. 2165/00003495-200059020-00012.
- Song J, Kim WM, Lee SH, Yoon MH. Dexmedetomidine for sedation of patients undergoing elective surgery under regional

# Almaji et al: Laparoscopic Appendectomy

- anesthesia. Korean J Anesthesiol. 2013;65:203–208. Available from: https://dx.doi.org/10.4097/kjae.2013.65.3.203.
- 22. Niu XY, Ding XB, Guo T, Chen MH, Fu SK, Li Q. Effects of intravenous and intrathecal dexmedetomidine in spinal anesthesia: a meta-analysis. CNS Neurosci Ther. 2013;19:897–904. Available from: https://doi.org/10.1111/cns.12172.
- 23. Sinclair DR, Chung F, Mezei G. Can Postoperative Nausea and Vomiting Be Predicted? Anesthesiology. 1999;91(1):109–118. Available from: https://dx.doi.org/10.1097/00000542-199907000-00018.
- Macdougall P. Postthoracotomy shoulder pain: diagnosis and management. Curr Opin Anaesthesiol. 2008;21(1):12–17.
- Bhatia T, Bhatia J. Intrathecal dextmedetomidine to reduce shoulder tip pain in laparoscopic cholecystectomies under spinal anesthesia. Anesth Essays Res. 2016;9(3):161. Available from: https://doi.org/10.4103/0259-1162.158010.
- Odeberg S, Ljungqvist O, Svenberg T, Gannedahl P, Bäckdahl M, von Rosen A, et al. Haemodynamic effects of pneumoperitoneum and the influence of posture during anaes-

thesia for laparoscopic surgery. Acta Anaesthesiol Scand. 1994;38(3):276–283. Available from: https://dx.doi.org/10.1111/j.1399-6576.1994.tb03889.x.

**Copyright:** © the author(s), 2021. It is an open-access article distributed under the terms of the Creative Commons Attribution License (CC BY 4.0), which permits authors to retain ownership of the copyright for their content, and allow anyone to download, reuse, reprint, modify, distribute and/or copy the content as long as the original authors and source are cited.

**How to cite this article:** Almaji BS, Dhumal PR, Bhalerao PM. Spinal Anaesthesia for Laparoscopic Appendectomy - Single Center Pilot Study. Acad. Anesthesiol. Int. 2021;6(1):27-31.

DOI: dx.doi.org/10.21276/aan.2021.6.1.6

Source of Support: Nil, Conflict of Interest: None declared.