Spectrum of Magnetic Resonance imaging in Afebrile Pediatric Epilepsy

Ajay Upadhyay¹, Asutosh Dave², Jaideep jagani³, Mayankkumar Patel³, Nishant Patel³, Sarita Mirchandani³

¹Associate Professor, Department of Radiodiagnosis, GCS Medical College, Hospital and Research Center, Ahmedabad, ²Professor & Head, Department of Radiodiagnosis, GCS Medical College, Hospital and Research Center, Ahmedabad, ³Resident, Department of Radiodiagnosis, GCS Medical College, Hospital and Research Center, Ahmedabad

Abstract

Background: Pediatric neurological disorders are commonly encountered. Epilepsy is one of the most common neurological disorder in childhood. Clinically diagnosis is established by two or more unprovoked seizures at least 24 hours apart. It has got considerable importance due to fact that it can cause anxiety in parents. Cortical malformations characterized by abnormal structure of cerebral cortex are one of the major cause for epilepsy. Magnetic resonance imaging is the modality of choice to evaluate the structural anomaly, the cause of seizure disorder and to assess the potential need for surgery. In this study, we tried to evaluate the spectrum of MRI imaging to evaluate afebrile pediatric epilepsy. Subjects and Methods: The study was retrospective cross sectional study. We collected data of 400 patients of pediatric epilepsy who underwent non contrast MRI evaluation during June 2017 to January 2019 at department of Radio-diagnosis at GCS Medical college, Hospital and Research Center. Exclusion criteria consist of a recent history of fever and clinical laboratory parameters of any infective cause. MRI was done using 1.5 Tesla equipment. Sequences included Sagittal T1-weighted spin echo (SE), Axial T2-weighted fast spin echo (FSE), Coronal oblique fast fluid attenuated inversion recovery (FLAIR), Axial diffusion weighted single-shot spin-echo echoplanar, Axial 3D inversion recovery prepped fast SPGR (spoiled gradient recalled). Results: The most common detected changes were unilateral and bilateral mesial temporal sclerosis (21% & 9% respectively), cortical dysplasia (1.5%), migrational anomalies, neurocutaneous syndromes and few cortical neoplasms (0.5 to 1%). Conclusion: MRI in today's world plays a deciding role in diagnostic work-up of a child with epilepsy.

Keywords: MRI, Epilepsy, Afebrile.

Corresponding Author: Dr. Jaideep Jagani, Resident, Department of Radiodiagnosis, GCS Medical College, Hospital and Research Center, Ahmedabad.

Received: May 2019 Accepted: May 2019

Introduction

Pediatric neurological disorders are commonly encountered. Epilepsy is one of the most common neurological disorder in childhood. Clinically diagnosis is established by two or more unprovoked seizures at least 24 hours apart. It has got considerable importance due to fact that it can cause anxiety in parents.^[1-3]

Cortical malformations characterized by abnormal structure of cerebral cortex are one of the major cause for epilepsy. Magnetic resonance imaging is the modality of choice to evaluate the structural anomaly, the cause of seizure disorder and to assess the potential need for surgery.

In this article, we attempt to evaluate the spectrum of MRI imaging to evaluate afebrile pediatric epilepsy. The most common detected changes were unilateral and bilateral mesial temporal sclerosis, cortical dysplasia, migrational anomalies, neurocutaneous syndromes and few cortical neoplasms.

Subjects and Methods

The study was retrospective cross sectional study. We

collected data of 400 patients of pediatric epilepsy who underwent non contrast MRI evaluation during June 2017 to January 2019 at department of Radio-diagnosis at GCS Medical College, Hospital and Research Center. Exclusion criteria consist of a recent history of fever and clinical laboratory parameters of any infective cause. MRI was done using 1.5 Tesla equipment. Sequences included Sagittal T1-weighted spin echo (SE), Axial T2-weighted fast spin echo (FSE), Coronal oblique fast fluid attenuated inversion recovery (FLAIR), Axial diffusion weighted single-shot spin-echo echoplanar, Axial 3D inversion recovery prepped fast SPGR (spoiled gradient recalled).

Results

The clinical presentation varied from focal seizures to a neurological deficit, fainting spells and generalized tonic-clonic seizures in some patients. Out of all scans 260 cases has no obvious MR discernible brain lesions.

Mesial temporal sclerosis was one of the common lesions found in our study. It compromised approx. 30 % of the total cases examined. Unilateral Mesial temporal sclerosis was more common, closely followed by bilateral mesial temporal sclerosis.

Table 1: MRI findings in pediatric epilepsy patients

| Findings | Number of cases | Percentage |
|---------------------------|-----------------|------------|
| Normal | 260 | 65% |
| U/L Mesial temporal | 84 | 21% |
| sclerosis | | |
| B/L Mesial temporal | 36 | 9 % |
| sclerosis | | |
| Tuberous Sclerosis | 04 | 1% |
| Lissencephaly | 02 | 0.5% |
| Cortical Neoplasms | 04 | 1 % |
| Hemimegalancephaly | 02 | 0.5% |
| Heterotropias | 02 | 0.5% |
| Focal cortical dysplasias | 06 | 1.5% |
| Total | 400 | 100 % |

Malformation of Cortical development mainly focal cortical dysplasia accounted for 1.5% of the cases.

Tuberous sclerosis also accounted for about 1% of the total cases.

Other causes like megalencephaly, heterotopias and lissencephaly amounted approximately 2 % of total patients. We also detected 4 cases of cortical neoplasm namely dysembryoplastic neuroepithelial tumor consisting of about 1 % of the cases.

Discussion

Mesial temporal sclerosis (MTS)

Mesial temporal sclerosis refers to the formation of an epileptogenic focus due to neuronal loss and gliosis of the hippocampus. [4] Other than having a strong association with complex partial, MTS is also known to be the most common structural abnormality in human epilepsy. [5,6]

The two primary MRI findings include hippocampal atrophy which is recognized by asymmetry in the case of unilateral atrophy and increased signal intensity of the hippocampus on T2-weighted images.^[7]

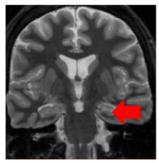

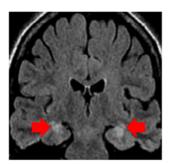

Unilateral Mesial Temporal Sclerosis

Bilateral Mesial Temporal Sclerosis

Secondary MR features suggesting MTS include temporal horn dilatation, loss of hippocampal signal on T1WI, loss of hippocampal head digitations, loss of commissural white matter and poor parahippocampal gray-white matter definition. [8-11]

There could be associated ipsilateral atrophy of the temporal lobe, thalamus, and fornix and mamillary body. Quantitative volumetric (3D SPGR) imaging increases sensitivity for MTS detection, particularly in bilateral

involvement.[12]

Focal cortical dysplasia (FCD)

FCD is a localized region of the cerebral cortex formed by abnormal neurons and glial cells. FCD Type II is known to be one of the leading causes of epilepsy, both in children and in adults. Most often located in the central and precentral cortex. Managed routinely by surgical resection. [14]

On MRI, it appears as areas of cortical thickening with an indistinct gray-white matter junction. There also occur areas of abnormal signal intensity extending from the gray-white matter junction to margin of the lateral ventricle. These foci show high signal intensity on T2- weighted images and low signal intensity on T1-weighted images.^[15]

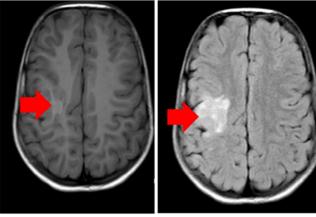

Focal cortical dysplasia

Ther findings include macrogyria and abnormally widened or deep sulci. In some patients, a linear or curvilinear focus of abnormal signal intensity extends from the cortical-white matter junction to the ventricular surface this is referred to as the trans mantle sign and appears to be unique for FCD Type II when seen. [16]

Hemimegalencephaly

Hemimegalencephaly is the enlarged and dysplastic hamartomatous overgrowth of part or all of the cerebral hemisphere. There is moderate-to-marked enlargement of complete or part of a cerebral hemisphere, which can be normal or dysplastic. (17) Gray white matter junction appears indistinct. Heterotopia and astrocytosis will show variable degrees of abnormal T1 and T2 prolongation of the white matter. The enlarged lateral ventricles showed a characteristic shape of the frontal horns that appears straight and pointed anteriorly and superiorly.

Classic (type I) lissencephaly

It occurs in two forms. The "complete" form will show complete agyria whereas the "incomplete" forms have parietooccipital agyria with frontotemporal pachygyria. There will be a loss of gray-white matter differentiation with cortical thickening and thin subcortical white matter. T2-weighted MR image may show a peripheral band of high signal intensity, commonly in the parietooccipital cortex. Cerebral configuration is oval or an hourglass with shallow Sylvian fissures due to lack of or incomplete

operculization.[19-21]

Cobblestone (type II) lissencephaly

In cobblestone lissecephaly, the patient will have nodular brain surface, ocular anomalies, and congenital muscular disorders.^[22]

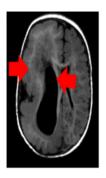

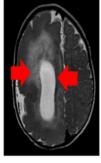

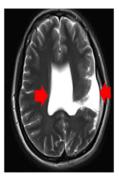

Hemimegalencephaly

Heterotopia

Heterotopia defines as collections of normal neurons located in unusual locations, anywhere from the subependymal region to the cerebral cortex. There may be associated pachygyria, agenesis of the corpus callosum, Chiari II malformation, arachnoid cyst, schizencephaly, and cephalocele.

Periventricular (subependymal) heterotopias

These abut the ventricular wall. Most common location is trigone and occipital horns of the lateral ventricles. They are usually bilateral with a predilection for the right cerebral hemisphere. On MRI, they appear as round-to- oval nodules, isointense to the cortex on all pulse sequences, with no post-contrast enhancement. [23]

Subcortical heterotopias

They may be involving the subcortical or deep white matter. The overlying cortex appears thin with shallow sulci. The affected hemisphere may decrease in size. SCH may have a nodular, curvilinear, or mixed form. [24]

MR spectroscopy can differentiate heterotopia from a low-grade glioma. Heterotopia will show metabolites similar to those of normal brain parenchyma. Low-grade gliomas will show a decrease of N-acetyl-aspartate and increase of choline peak. [25,26]

Band (laminar) heterotopia

It is due to an early arrest of neuronal migration. Band heterotopia will have a smooth layer of the gray matter that often follows the curvature of the overlying cortex. On MR imaging, it shows the typical 3-layer cake (continuous double cortex) in which there is an interposition of thin white matter band between the cortex and the subcortical layer of band heterotopias. The cortex may be relatively normal or pachygyria. [27]

Schizencephaly

Schizencephaly appears as a CSF-filled cleft which extends medially from the subarachnoid space to ventricular system.

Dysmorphic gray matter lines the wall of the cleft. The cleft may be small or large, unilateral or bilateral. The gray matter may extend to the lateral ventricle as subependymal heterotopia. The anomaly may be of the open-lip or closed-lip type. Closed-lip schizencephaly has gray matter lined lips, which are in contact with each other. Open-lip schizencephaly will have separated lips and a cleft of CSF extending to the underlying ventricles.It may show association with optic nerve hypoplasia, septo-optic dysplasia, absent septum pellucidum, pachygyria, PMG, heterotopia, and arachnoid cysts.^[28]

Tuberous sclerosis

Salient features of TSC are cortical tubers, white matter radial migration lines, subependymal nodules and subependymal giant cell astrocytomas.

Tubers

The cerebrum is the most common location of tubers, predominantly (90%) in the frontal lobes. Tubers typically appear as areas of increased signal intensity in the cortical and subcortical regions on T2-weighted and FLAIR MR images. The majority of tubers are multiple in numbers. Unlike cortical tubers, cerebellar tubers are usually wedgeshaped and not epileptogenic. Tubers are rare in the brainstem and spinal cord. [29,30]

Subependymal nodules

These are areas of confluent hypertrophic tissue located at the walls of lateral ventricles. Though caudothalamic groove in the region of the foramen of Monro is the most common location of these nodules, they can occur anywhere along the ventricular surface.

Subependymal giant cell astrocytoma

Subependymal giant cell astrocytomas grow in an indolent manner which results in ventricular obstruction and hydrocephalus.

Radial migration lines

These lines are primarily located in the subcortical white matter and are sometimes in association with tubers. They occur along expected path of cortical migration and represents heterotopic glia and neurons.^[31]

Microcephaly

A patient suffering from tuberous sclerosis has been found to have decreased cerebral gray and white matter volume than those of age-matched controls. Statistically, significant microencephaly is seen in both TSC patients with and those without a history of epilepsy.^[32]

Cortical Neoplasms

The superficial cerebral gliomas are important because of various underdescribed features. They tend to manifest in younger patients with refractory seizures and resection of these tumors is often curative. The majority of them are graded as WHO grade I tumors except pleomorphic xanthoastrocytoma. Characteristic imaging features include involvement of the cortical gray matter, soft- tissue and

cystic components, and enhancement of the soft tissue portion of the mass

Dysembryoplastic neuroepithelial tumor

The temporal lobe is the most common site (62%), followed by the frontal lobe (31%). The majority of dysembryoplastic neuroepithelial tumors confines to the cortical gray matter, but may also arise within the caudate nucleus, cerebellum, or pons.

At MR imaging, DNET most commonly seen as cortical masses that are T1-hypointense and T2-hyperintense with no perifocal vasogenic edema. Some lesions may appear as a bulky gyrus, producing a soap-bubble appearance at the cortical margin. About one-third of dysembryoplastic neuroepithelial tumors enhances following intravenous administration of contrast material. [33]

Conclusion

MR imaging is a valuable tool for the diagnosis of disorders of cortical malformation and others disorders. It helps in demonstrating the morphology, distribution, and extent of cortical disorders. Moreover, it can identify the associated congenital anomalies and related syndromes. MRI in today's world plays a deciding role in diagnostic work-up of a child with epilepsy.

References

- Michoulas A, Farrell K, Connolly M. Approach to a child with a first afebrile seizure. BCMJ. 2011;53:274-7.
- Leventer RJ, Guerrini R, Guerrini R, Dobyns WB. Malformation of cortical development and epilepsy. Dialogues Clin Neurosci. 2008;10(1):47-62.
- Mikati AM. Partial seizures and related epilepsy syndromes. In: Kliegman RM, Stanton BF, Geme JWS, Schor NF, Behrman RE, eds. Nelson textbook of pediatrics. Philadelphia: Saunders, an imprint of Elsevier Inc; 2012;2021.
- Andermann FC, Gloor P, Lopes-Cendes I. Atrophy of mesial structures in patients with temporal lobe epilepsy: cause or consequence of repeated seizures? Ann Neurol. 1993;34(6):795-801.
- Falcon MA. Mesial temporal (Ammon's Horn) sclerosis as a common cause of epilepsy: etiology, treatment and prevention. Lancet. 1974:2:767-70.
- Engel J. Recent advances in surgical treatment of temporal lobe epilepsy. Acta Neurolscan. 1992;86:71-80.
- Bronen RA, Cheung G, Charles JT, Kim JH, Dennis D. Imaging findings in hippocampal sclerosis: correlation with pathology. AJNR. 1991;12:933-40.
- Gupta RG. Magnetic resonance imaging of temporal lobe epilepsy. App Radiol. 2002;31:12.
- Sanghvi DA, Patel Z, Patankar T. Magnetic resonance imaging: Current and emerging applications in the study of the central nervous system. J Postgrad Med. 2010;56:88-97.
- Mamourian AC, Rodichok L, Towfighi J. The asymmetric mamillary body: associated with medial temporal lobe disease demonstrated with MR. Am J Neuroradiol. 1995;16:517-22.
- Baldwin GN, Tsuruda JS, Maravilla KR. The fornix in patients with seizures caused by unilateral hippocampal sclerosis: detection of unilateral volume loss on MR images. Am J Roentgenol. 1994:162:1185-9.
- 12. Meiners LC, Witkamp TD, De Kort Gap. Relevance of temporal lobe

- white matter changes in hippocampal sclerosis magnetic resonance imaging and histology. Invest Radiol. 1999;34:38-45.
- Barkovich AJ, Kuzniecky RI, Jackson GD, Guerrini R, Dobyns WB. A developmental and genetic classification for malformations of cortical development. Neurol. 2005;65:1873-87.
- Colombo N, Tassi L, Galli C. Focal cortical dysplasias: MR imaging, histopathologic and clinical correlations in surgically treated patients with epilepsy. Am J Neuroradiol. 2003:24:724-33.
- Colombo N, Salamon N, Raybaud C, Ozkara C, Barkovich AJ. Imaging of malformations of cortical development. Epileptic Disord. 2009;11:194-205.
- 16. Urbach H, Scheffler B, Heinrichsmeier T. Focal cortical dysplasia of Taylor's balloon cell type: a clinicopathological entity with characteristic neuroimaging and histopathological features, and favorable postsurgical outcome. Epilepsia. 2002;43:33-40.
- Barkovich AJ, Chuang SH. Unilateral megalencephaly: correlation of MR imaging and pathologic characteristics. Am J Neuroradiol. 1990;11:523-31.
- Flores-Sarnat L. Hemimegalencephaly I. Genetic, clinical, and imaging aspects. J Child Neurol. 2002;17:373-84.
- Aicardi J. The agyria-pachygyria complex: a spectrum of cortical malformations. Brain Dev. 1991;13:1-8.
- Barkovich AJ, Koch TK, Carrol CL. The spectrum of lissencephaly: report of ten cases analyzed by magnetic resonance imaging. Ann Neurol. 1991;30:139-46.
- Kinsmen SL, Johnston MV. Disorder of neuronal migration. In: Kliegman RM, Stanton BF, Geme JWS, Schor NF, Behrman RE, eds. Nelson textbook of pediatrics. Philadelphia: Saunders, an imprint of Elsevier Inc; 2012:2003.
- Barkovich J. Neuroimaging manifestations and classification of congenital muscular dystrophies. AJNR Am J Neuroradiol. 1998;19:1389-96.
- Raymond AA, Fish DR, Stevens JM, Sisodiya SM, Alsanjari N, Shorvon SD. Subependymal heterotopia: a distinct neuronal migration disorder associated with epilepsy. J Neurol Neuro Surg Psychiat. 1994;57:1195-202.
- Barkovich AJ, Kjos BO. Gray matter heterotopias: MR characteristics and correlation with developmental and neurological manifestations. Radiol. 1992;182:493-9.
- Widjaja E, Griffiths P, Wilkinson I. Proton MR spectroscopy of polymicrogyria and heterotopia. AJNR Am J Neuroradiol. 2003:24:2077-81.
- Vuori K, Kankaanranta L, Ha'kkinen A. Low-grade gliomas and focal cortical developmental malformations: differentiation with proton MR spectroscopy. Radiol. 2004;230:703-8.
- 27. Gallucci M, Bozzao A, Curatolo P. MR imaging of incomplete band heterotopia. AJNR Am J Neuroradiol. 1991;12:701-2.
- Barkovich AJ, Kjos BO. Schizencephaly: correlation of clinical findings with MR characteristics. AJNR Am J Neuroradiol. 1992;13:85-94.
- Braffman BH, Bilaniuk LT, Naidich TP. MR imaging of tuberous sclerosis: pathogenesis of this phakomatosis, use of gadopentetate dimeglumine, and literature review. Radiol. 1992;183:227-38.
- DiPaolo D, Zimmerman RA. Solitary cortical tubers. Am J Neuroradiol. 1995;16:1360-4.
- 31. Griffiths PD, Bolton P, Verity C. White matter abnormalities in tuberous sclerosis complex. Acta Radiol. 1998;39:482-6.
- 32. Chandra PS, Salamon N, Nguyen ST. Infantile spasm-associated microencephaly in tuberous sclerosis complex and cortical dysplasia. Neurol. 2007;68:438-45.
- Koeller KK, Dillon WP. MR appearance of dysembryoplastic neuroepithelial tumors (DNT). AJNR Am J Neuroradiol. 1992;13:1319-25.
- Ahluwalia, V., Sharma, N., Chauhan, A., Narayan, S., Saharan, P., & Agarwal, D. (2016). MRI imaging in afebrile pediatric epilepsy: experience sharing. International Journal of Contemporary Pediatrics, 4(1), 300-305.

Copyright: © the author(s), publisher. Asian Journal of Medical Radiological Research is an Official Publication of "Society for Health Care & Research Development". It is an open-access article distributed under the terms of the Creative Commons Attribution Non-Commercial License, which permits unrestricted non-commercial use, distribution, and reproduction in any medium, provided the original work is properly cited.

How to cite this article: Upadhyay A, Dave A, Jagani J, Patel M, Patel N, Mirchandani S. Spectrum of Magnetic Resonance imaging in Afebrile Pediatric Epilepsy. Asian J. Med. Radiol. Res. 2019;7(1):47-51.

DOI: dx.doi.org/10.21276/ajmrr.2019.7.1.11

Source of Support: Nil, Conflict of Interest: None declared.

