Assessment of Visual Outcome in Patients with Phacolytic Glaucoma- A Clinical Study

Sanjeev Rohatgi¹, Malini Vohra², Preeti Chaubey³, Rajesh Ranjan⁴

¹Professor, Department of Ophthalmology, Rama Medical College Hospital and Research Centre, Kanpur, ²Assistant Professor, Rama Medical College, Kanpur, ³Senior Resident, Rama Medical College, Kanpur, ⁴Associate Professor, Dept. of Community Medicine, Saraswathi Institute of Medical Sciences, Pilkhuwa, Hapur, UP.

Abstract

Background: Cataractous lenses manifest a number of changes such as protein modification. The present study was conducted to assess factors affecting the visual outcome in patients with phacolytic glaucoma. **Subjects and Methods:** Present study was conducted on 56 patients of phacolytic glaucoma of both genders. Patients were subjected to slit lamp examination. Fundus examination, IOP measurement and gonioscopy were done in all cases. Small Incision Cataract Surgery was done followed by posterior chamber intraocular lens implantation in all cases. **Results:** Out of 58 patients, males were 58 and females were 26. Common complications were visual disturbances in 1, iritis in 7 and hyphema in 2 cases. The difference was significant (P < 0.05). Clinical presentation was deep anterior chamber with flare in 40, lens matter in anterior chamber in 6 and pseudohypopyon in 12 cases. **Conclusion:** Authors found that the outcome found to be better. There were less complications in the groups.

Keywords: Cataract, hyphema, Phacolytic glaucoma.

Corresponding Author: Dr. Rajesh Ranjan, Associate Professor, Dept. of Community Medicine, Saraswathi Institute of Medical Sciences, Pilkhuwa, Hapur, UP.

Received: November 2019 Accepted: November 2019

Introduction

Cataractous lenses manifest a number of changes such as protein modification, lipid disturbances, and lens electrolyte imbalance. There is increased the formation of heavy molecular weight (HMW) protein aggregates characterized by linkage of the polypeptide chains through disulfide bonds formed as a result of oxidation of thiol groups on the protein. This leads to an increase in the water insoluble fraction of protein. The lens fibers are broken down into coarse angular fragments and then into smooth eosinophilic globules (Morgagnian globules).^[1]

Lens-induced glaucoma (LIG) is common in India. It is a common condition seen in patients with senile cataracts and is one of the commonest cause of secondary glaucoma, requiring an immediate attention and management to prevent blindness.^[2] These are heterogeneous group of disorders which develop through either open-angle or angleclosure mechanisms. Phacolytic glaucoma (PLG) and lens particle glaucoma are types of secondary open-angle glaucomas. The angle of anterior chamber is open with blockage of the trabecular meshwork by lens proteins.^[3] Phacomorphic glaucoma (PMG) and lens displacement glaucoma are types of secondary angle-closure glaucomas. Phacoanaphylactic uveitis, now termed as lens-induced uveitis, is not truly an anaphylactic reaction but is a granulomatous reaction that can cause open-angle or angleclosure glaucoma or combined open-angle and angleclosure glaucoma.^[4] The present study was conducted to assess factors affecting the visual outcome in patients with phacolytic glaucoma.

Subjects and Methods

The present study was conducted in the department of Ophthalmology. It comprised of 56 patients of phacolytic glaucoma of both genders. They were informed regarding the study and written consent was obtained. Ethical clearance was taken prior to the study.

General information such as name, age, gender etc. was recorded. Patients were subjected to slit lamp examination. Fundus examination, IOP measurement and gonioscopy were done in all cases. Small Incision Cataract Surgery was done followed by posterior chamber intraocular lens implantation in all cases. Results thus obtained were subjected to statistical analysis. P value less than 0.05 was considered significant.

Results

Table 1: Distribution of patients				
Total- 58				
Gender	Males	Females		
Number	32	26		

Rohatgi et al; Visual Outcome in Patients with Phacolytic Glaucoma

[Table 1 & Figure 1] shows that out of 58 patients, males were 58 and females were 26.

[Table 2 & Figure 2] shows that clinical presentation was deep anterior chamber with flare in 40, lens matter in anterior chamber in 6 and pseudohypopyon in 12 cases.

[Table 3] shows that common complications were visual disturbances in 1, iritis in 7 and hyphema in 2 cases. The difference was significant (P < 0.05).

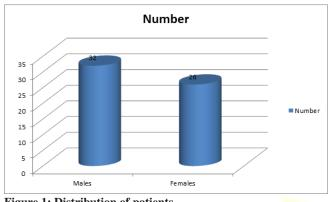

Figure 1: Distribution of patients

Table 2: Clinical Presentation				
Clinical Presentation	Number	P value		
Deep anterior chamber with flare	40	0.01		
Lens matter in anterior chamber	6			
Pseudohypopyon	12			

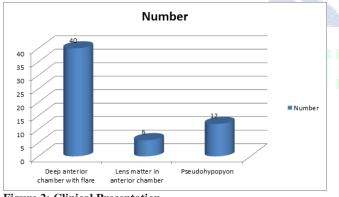

Table 3: Complications in patients				
Complications	Number	P value		
Vitreous disturbance	1	0.05		
Iritis	7			
Hyphema	2			

Discussion

The visual outcome and complication rate are the objective means of assessing the success of cataract surgery." While modern cataract extraction is safe and effective, irreversible blindness either from the complications of advanced untreated cataract or from the complications of surgery may occur. In addition associated ocular diseases increase the risk of complications and reduce the chances of a good

visual outcome.^[5]

As degeneration proceeds, proteins coagulate, lipids, crystals of cholesterol, tyrosine, leucine, and deposits of calcium carbonate and phosphate are formed.^[6] Subsequent events depend largely on the state of the capsule. If the capsule becomes impermeable by thickening and proliferation of the epithelium, water, and solutes are retained, and the nucleus is found floating in richly proteinaceous, milky fluid containing the coagulated end products of cortical degradation (Morgagnian cataract). If the capsule remains permeable, the imbibed water and soluble products of degeneration diffuse away and the lens shrinks.^[7] The present study was conducted to assess factors affecting the visual outcome in patients with phacolytic glaucoma.

In present study, out of 58 patients, males were 58 and females were 26. Mandal et al,^[8] found that phacolytic glaucoma occurs mainly in the age group of 50-70 years with a female preponderance. 46% of patients presented with hand movements, 40% with perception and projection of light, 14% with a defective projection of light. The mean pre-operative IOP was 44 mmHg. Iritis (34%) was the most common post-operative complication followed by hyphema (2%). A best corrected visual acuity of 6/12 or better was attained in 66% of patients. Out of 14% of patients presenting with a defective projection of light, only 2% had poor visual recovery.

We found that clinical presentation was deep anterior chamber with flare in 40, lens matter in anterior chamber in 6 and pseudohypopyon in 12 cases. Common complications were visual disturbances in 1, iritis in 7 and hyphema in 2 Moschos et al,^[9] found that the mean age of cases. presentation was 60.68 years with female to male ratio of 1.7:1. The best corrected visual acuity (BCVA) of 6/18 or more was found in 54% cases, whereas visual acuity of less than 6/60 was seen in 26% of cases. Visual acuity of 6/12 or better was achieved in 72% (p < 0.01) of cases with symptoms less than 2 weeks and in 59.10% of cases with IOP of less than 35 mm Hg at presentation. The mean IOP in cases with duration of symptoms of 2 to 4 weeks was 40.33 ± 9.36 mm Hg. Optic disk of the affected eye suffered damage in 42% of cases and in 80% of cases with symptoms for more than 2 weeks.

Gross et al,^[10] found that of 409 patients idiopathic (senile and presenile) cataract 385 were followed up for a minimum period of one year. Among these the final visual outcome was 6/12 or better in 208 eyes (54%) but visual acuity was 6/18 or less in 177 eyes (46%). Of these 177 eyes 127 eyes (71-8%) had poor vision due to preoperative ocular disorders and 31 (17-5%) due to surgical complications. The main ocular conditions which limited visual recovery were the presence of corneal opacities, hypermaturity of cataract, advanced glaucoma, senile macular degeneration, diabetic retinopathy, and postoperative retinal detachment in this order of frequency.

Conclusion

Rohatgi et al; Visual Outcome in Patients with Phacolytic Glaucoma

Authors found that the outcome found to be better. There were less complications in the groups.

References

- 1. Epstein DL. Diagnosis and management of lens-induced glaucoma. Ophthalmology 1982;89:227-30.
- Epstein DL, Jedziniak JA, Grant WM. Identification of heavymolecularweight soluble protein in aqueous humor in human phacolytic glaucoma. Invest Ophthalmol Vis Sci 1978;17:398-402.
- Lane SS, Kopietz LA, Lindquist TD, Leavenworth N. Treatment of phacolytic glaucoma with extracapsular cataract extraction. Ophthalmology 1988;95:749-53.
- Prajna NV, Ramakrishnan R, Krishnadas R, Manoharan N. Lens induced glaucomas – Visual results and risk factors for final visual acuity. Indian J Ophthalmol 1996;44:149-55.

- Singh G, Kaur J, Mall S. Phacolytic glaucoma Treatment by planned extra capsular cataract extraction with posterior chamber intraocular lens implantation. IJO 1994;42:145-7.
- 6. Ramakrishnan R, Krishnadas R. Posterior chamber lens implantation in phacolytic glaucoma. J TNOA 1995;XXXIII:19-22.
- Angra SK, Pradhan R, Garg SP. Cataract induced glaucoma An insight into management. Indian J Ophthalmol 1991;39:97-101.
- Mandal AK, Gothwal VK. Intraocular pressure control and visual outcome in patients with phacolytic glaucoma managed by extracapsular cataract extraction with or without posterior chamber intraocular lens implantation. Ophthalmic Surg Lasers 1998;29:880-9.
- Moschos M, Brouzas D, Papantois F. Extra capsular cataract extraction and PCIOL implantation in phacolytic glaucoma. Eur J Imp Refract Surg 1993;5:145-7.
- 10. Gross KA, Pearce JL. Phacolytic glaucoma with ECCE and primary IOL implantation. Cataract 1984;2:22-3.

Copyright: © the author(s), 2019. It is an open-access article distributed under the terms of the Creative Commons Attribution License (CC BY 4.0), which permits authors to retain ownership of the copyright for their content, and allow anyone to download, reuse, reprint, modify, distribute and/or copy the content as long as the original authors and source are cited.

How to cite this article: Rohatgi S, Vohra M, Chaubey P, Ranjan R. Assessment of Visual Outcome in Patients with Phacolytic Glaucoma- A Clinical Study. Asian J. Med. Res. 2019;8(4):OT07-OT09. DOI: dx.doi.org/10.21276/ajmr.2019.8.4.OT3

Source of Support: Nil, Conflict of Interest: None declared.

